SPOT TEST REPRO I

ACADEMIC**79**



01



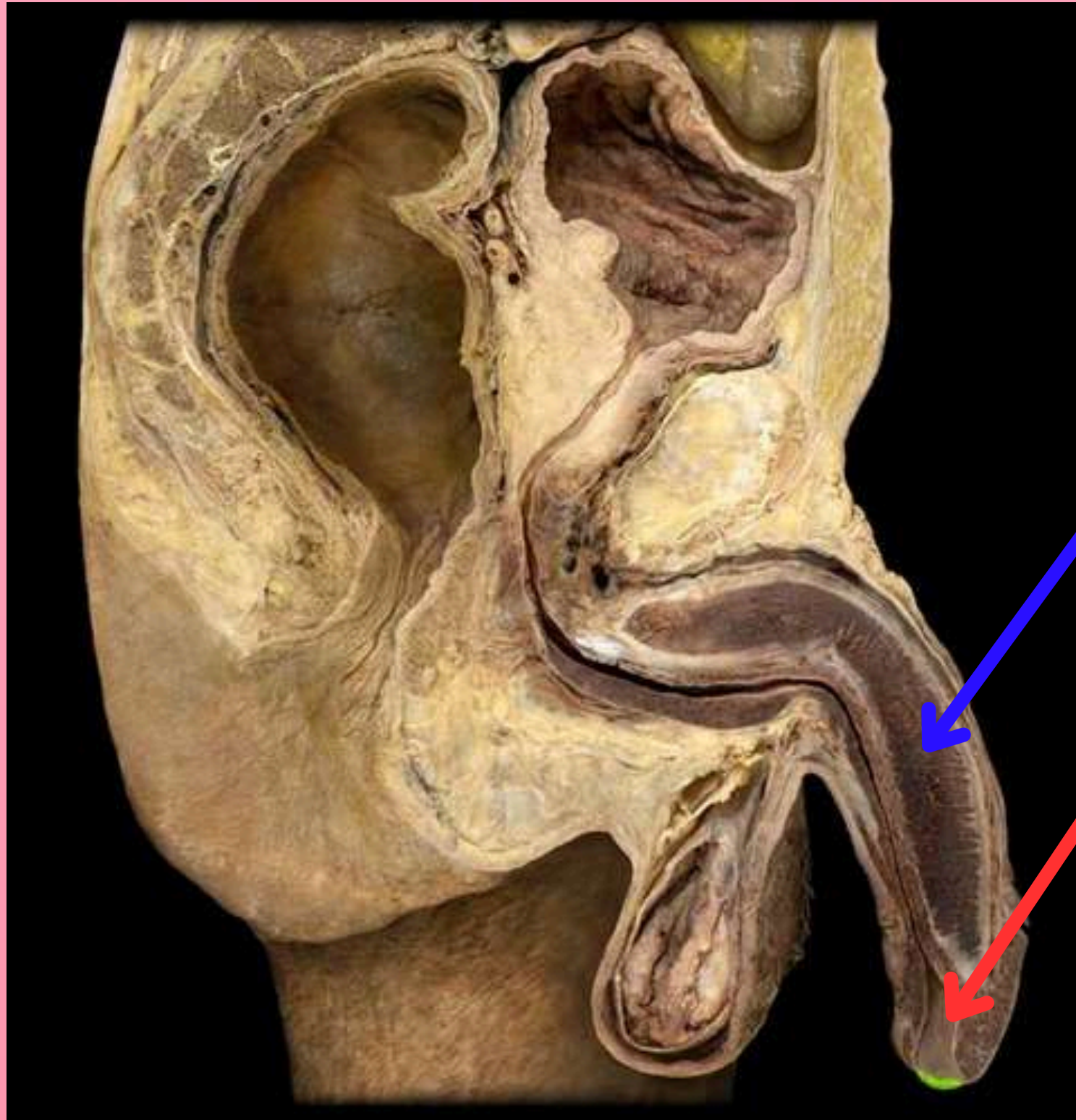

Q1 Identify structure **A**

- A. Corpus spongiosum
- B. Corpus cavernosum
- C. Puborectalis m.
- D. Pelvic diaphragm

Q2 Identify structure **B**

- A. Corpus spongiosum
- B. Corpus cavernosum
- C. Navicular fossa
- D. Penile urethra

02



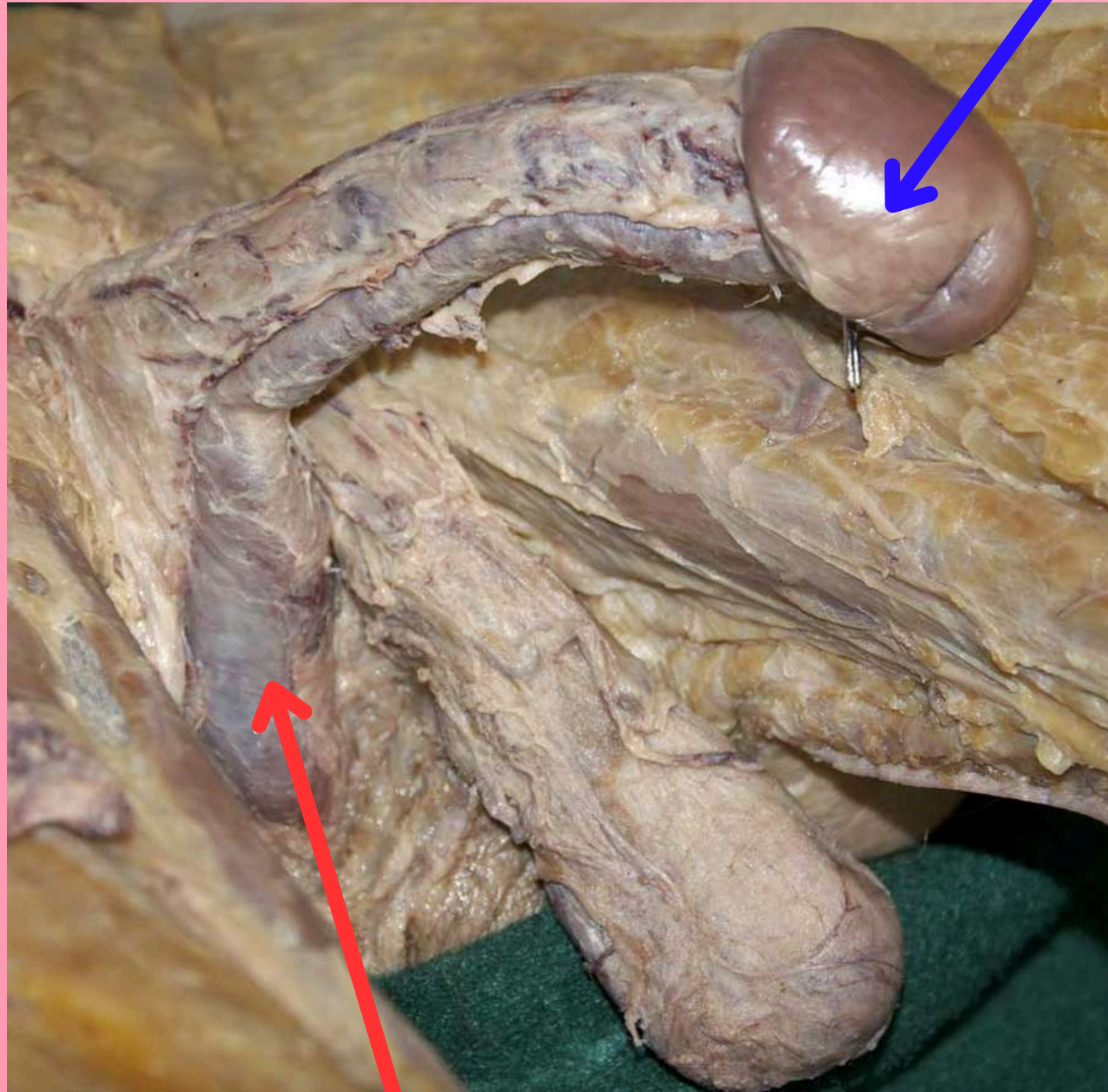

Q3 Identify structure **A**

- A. Glans penis
- B. Glans of clitoris
- C. Bulb of penis
- D. Crus of penis

Q4 Identify structure **B**

- A. Glans penis
- B. Glans of clitoris
- C. Bulb of penis
- D. Crus of penis

03



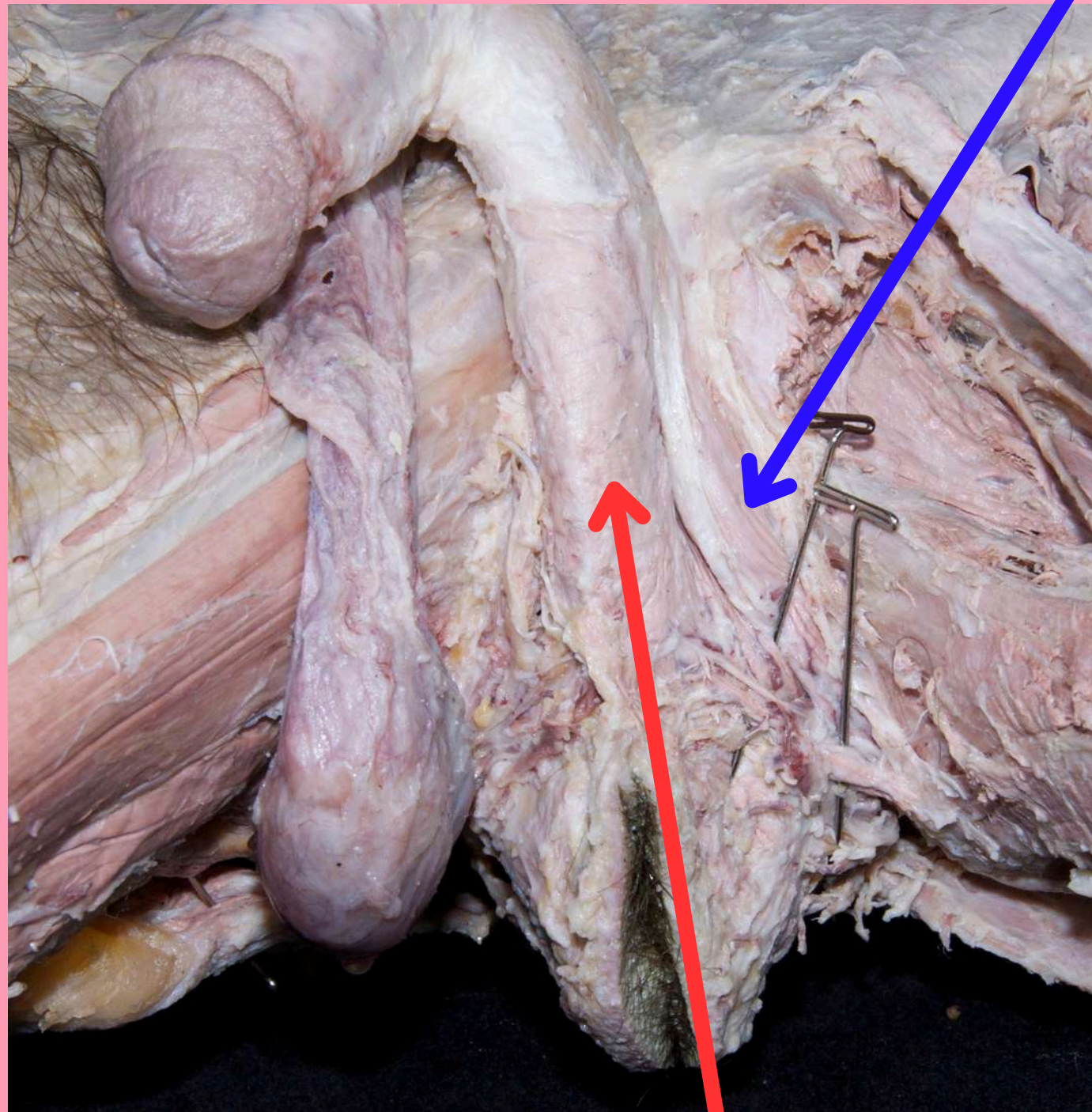

- Q5** Identify structure **A**
- A. Superficial transverse perineal m.
 - B. Ischiocavernosus m.
 - C. Bulbospongiosus m.
 - D. Deep transverse perineal m.

- Q6** Identify structure **B**
- A. Superficial transverse perineal m.
 - B. Ischiocavernosus m.
 - C. Bulbospongiosus m.
 - D. Deep transverse perineal m.

04



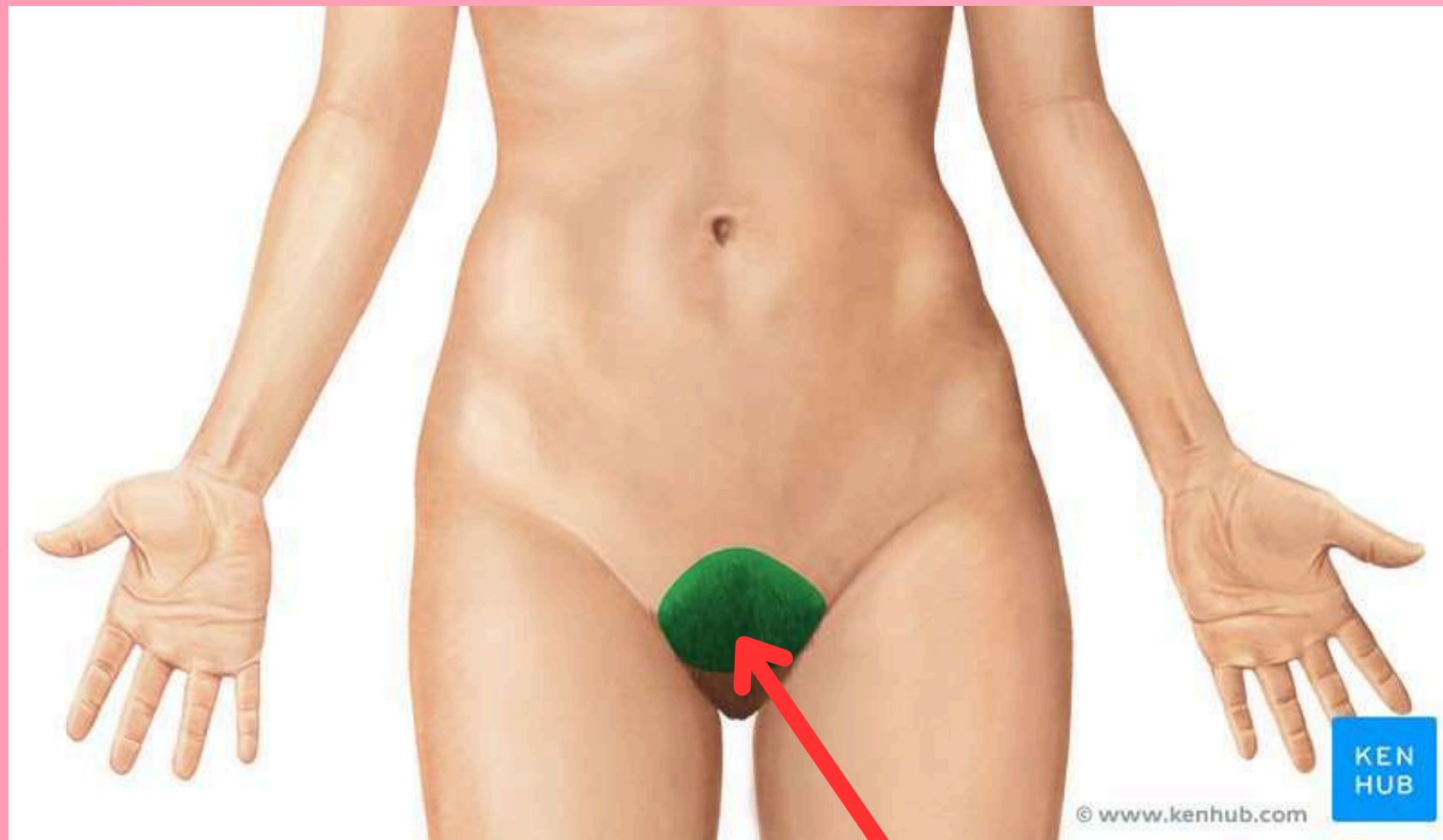

A

Q7 Identify area **A**

- A. Labia minora
- B. Labia majora
- C. Scrotum
- D. Mons pubis

Q8 What is the nerve that innervates skin in the area **A**

- A. Ilioinguinal nerve
- B. Iliohypogastric nerve
- C. Pudendal nerve
- D. Genitofemoral nerve

05



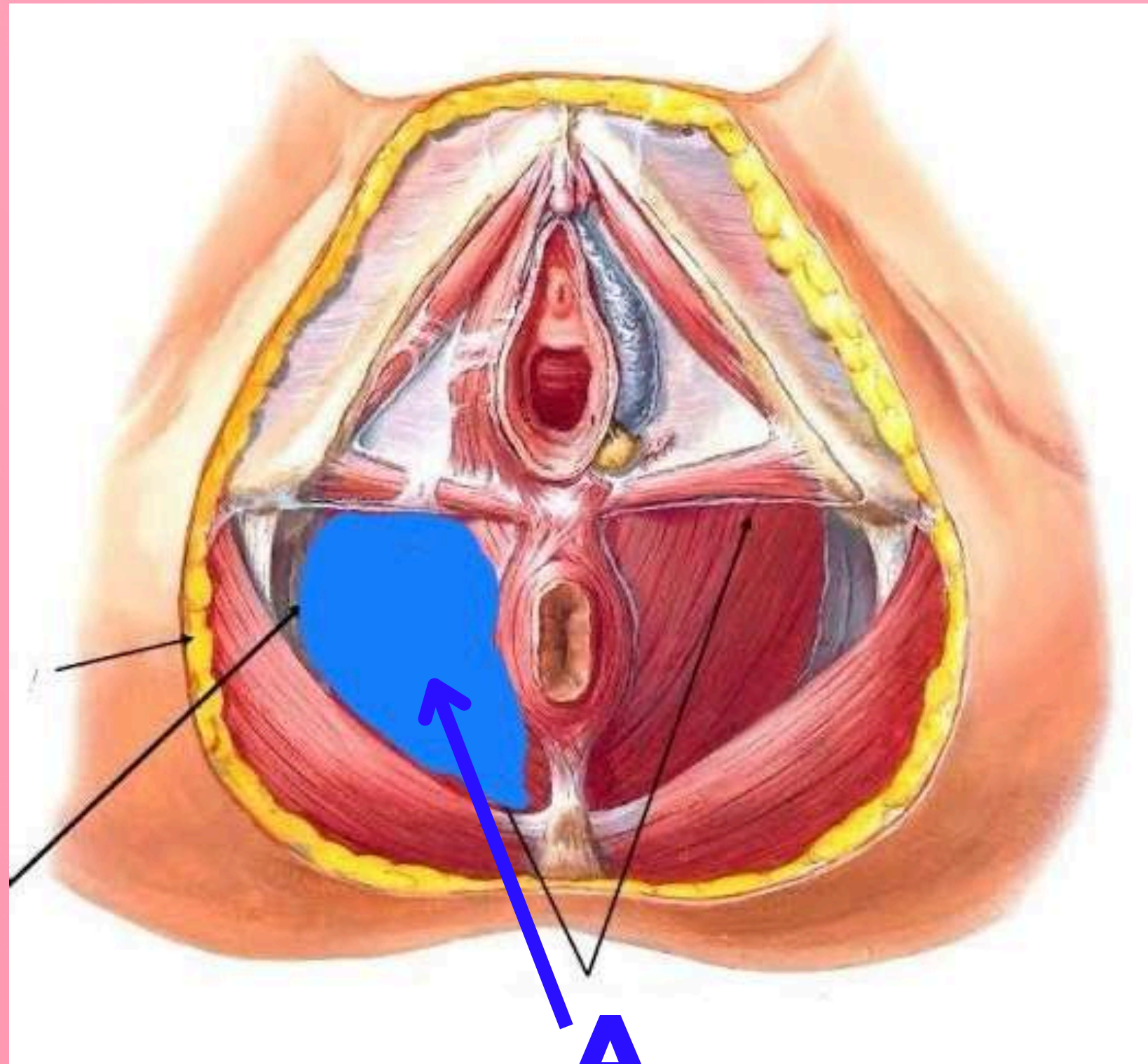

A

(ของจริงเป็นดินน้ำมันอุด)

Q9 Identify space **A**

- A. Urogenital triangle
- B. Ischiorectal fossa
- C. Superficial perineal pouch
- D. Deep perineal pouch

Q10 What is the roof of this area?

- A. Urogenital diaphragm
- B. Perineal membrane
- C. Pelvic diaphragm

06



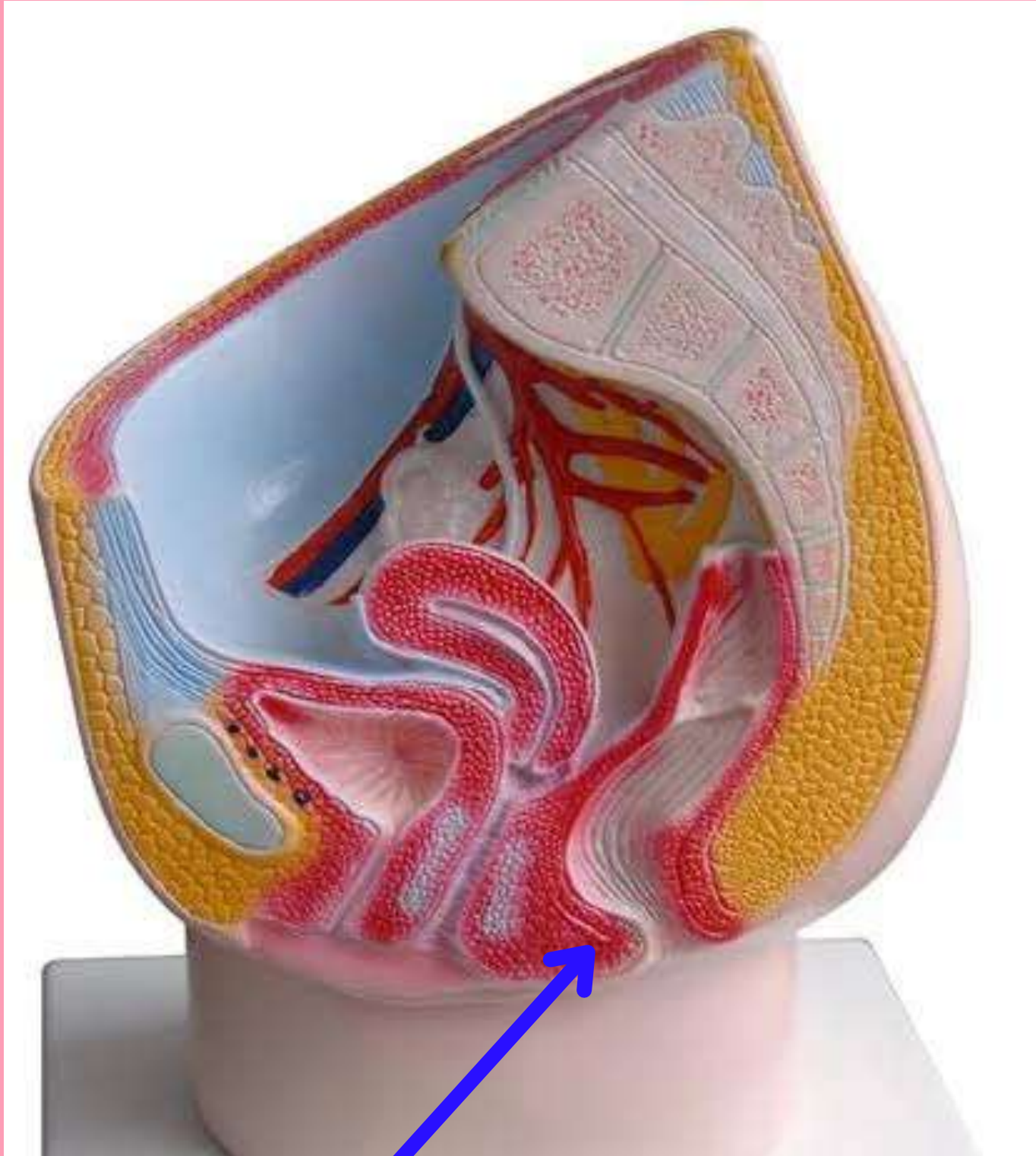

A (ของจริงเป็นโมเดล)

Q11 Identify muscle **A**

- A. Internal anal sphincter
- B. External anal sphincter
- C. Pelvic diaphragm
- D. Progenies diaphragm

Q12 What is the innervation to this muscle?

- A. Ilioinguinal nerve
- B. Iliohypogastric nerve
- C. Pudendal nerve
- D. Genitofemoral nerve

07



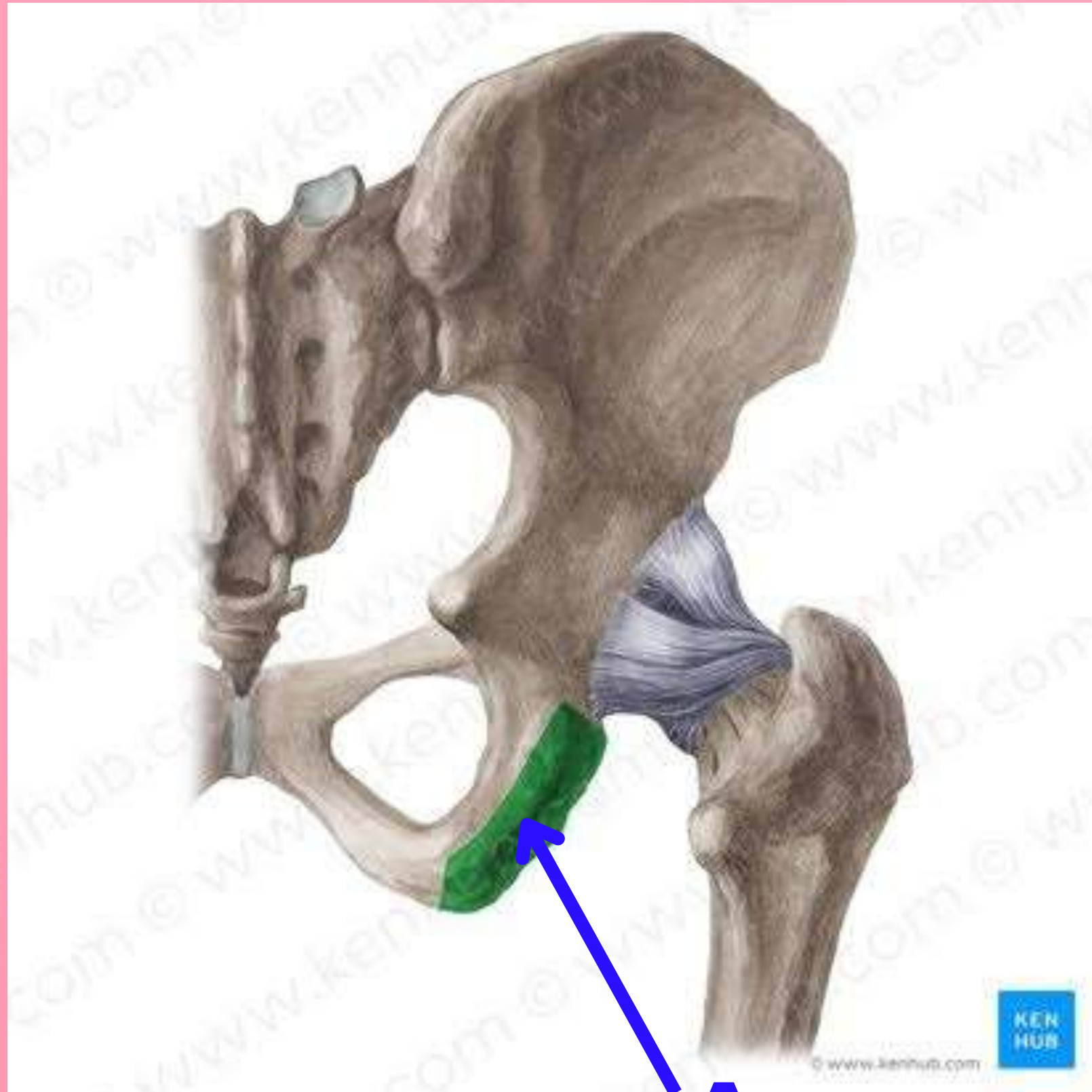

Q13 Identify structure **A**

- A. Ischial spine
- B. Ischial tuberosity
- C. Pubic ramus
- D. ASIS

Q14 Is it used in clinical pelvimetry?

- A. Yes
- B. No

08



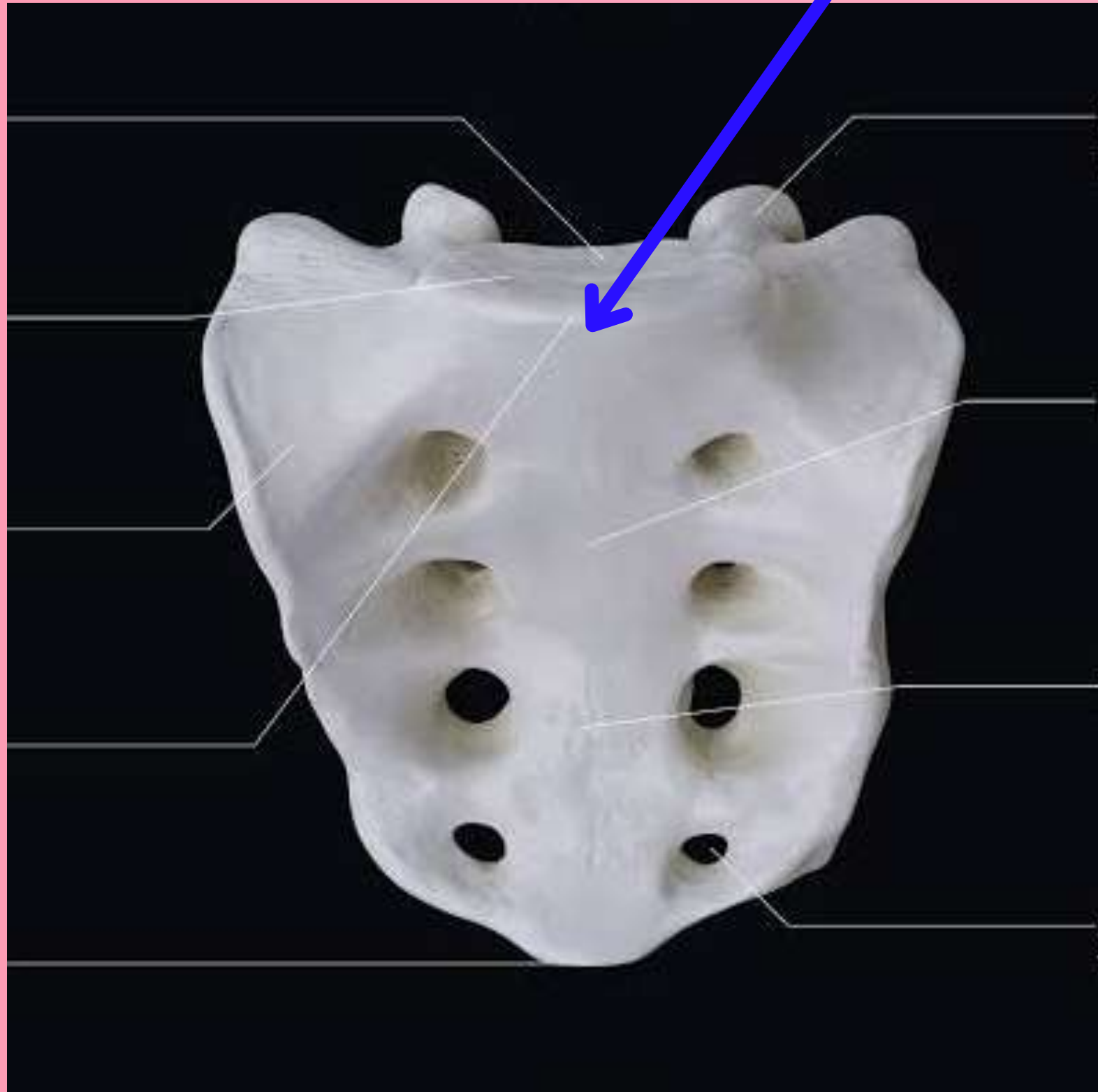

Q15 Identify structure **A**

- A. Sacral promontory
- B. Sacral ala
- C. Apex of sacrum
- D. Transverse line

Q16 Is it used in clinical pelvimetry?

- A. Yes
- B. No

09

A

B



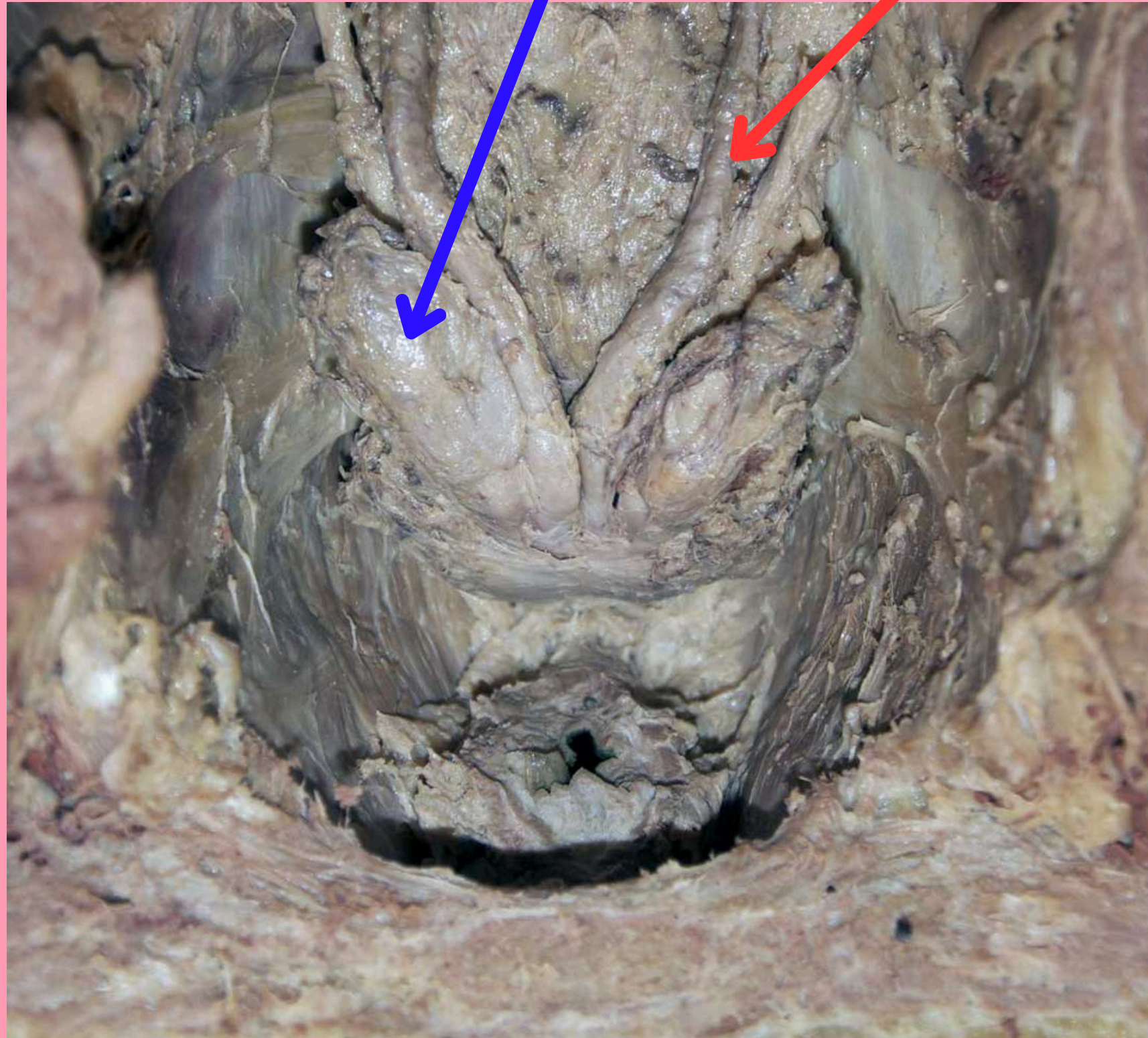

Q17 Identify structure **A**

- A. Seminal vesicle
- B. Prostate gland
- C. Cowper's gland
- D. Ductus deferens

Q18 Identify structure **B**

- A. Seminal vesicle
- B. Prostate gland
- C. Cowper's gland
- D. Ductus deferens

10

A



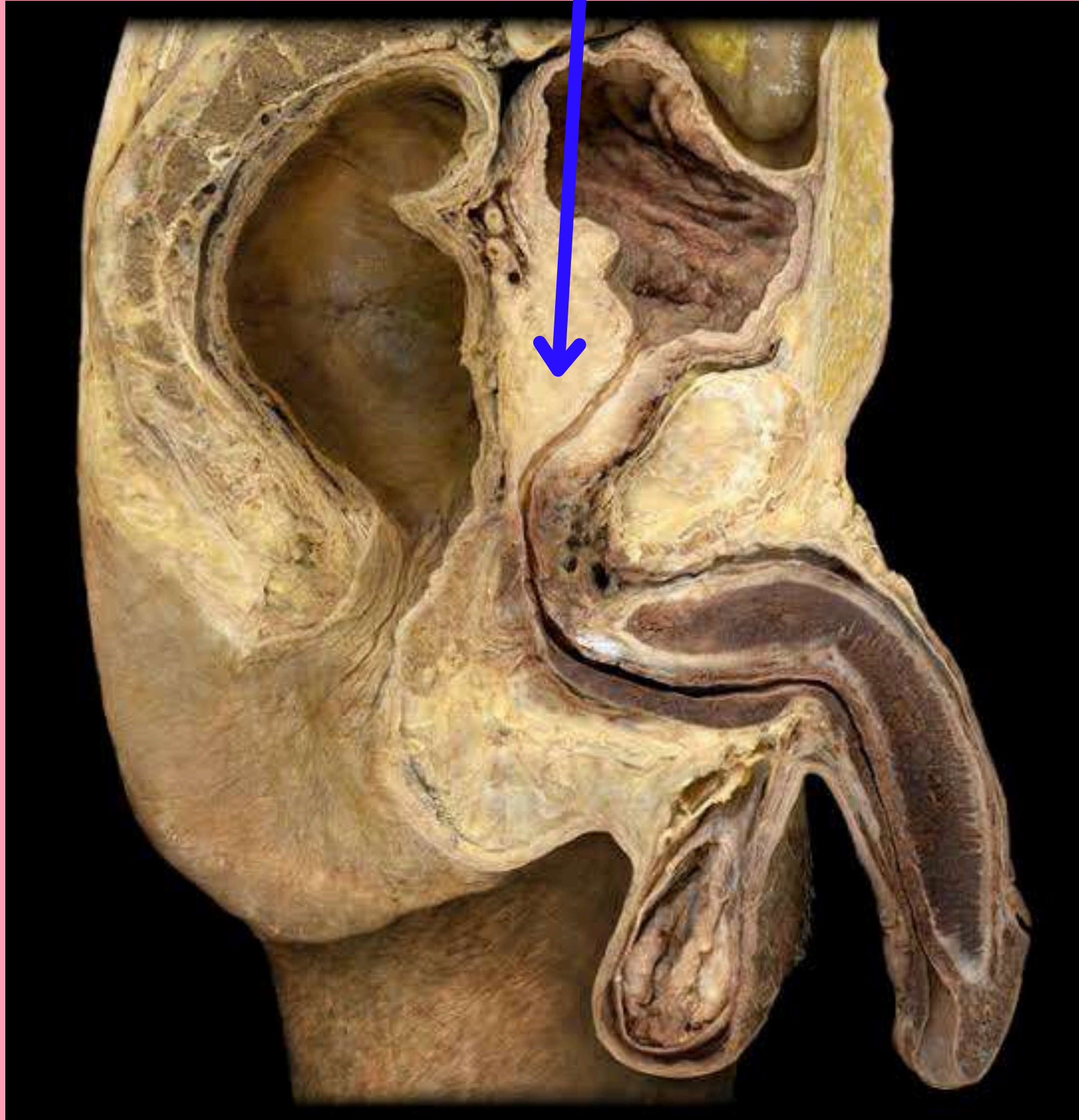

Q19 Identify structure **A**

- A. Seminal vesicle
- B. Prostate gland
- C. Cowper's gland
- D. Ductus deferens

Q20 Which structure is homologous to this structure?

- A. Cowper's gland
- B. Bartholin's gland
- C. Skene's gland
- D. None of the above

11

A



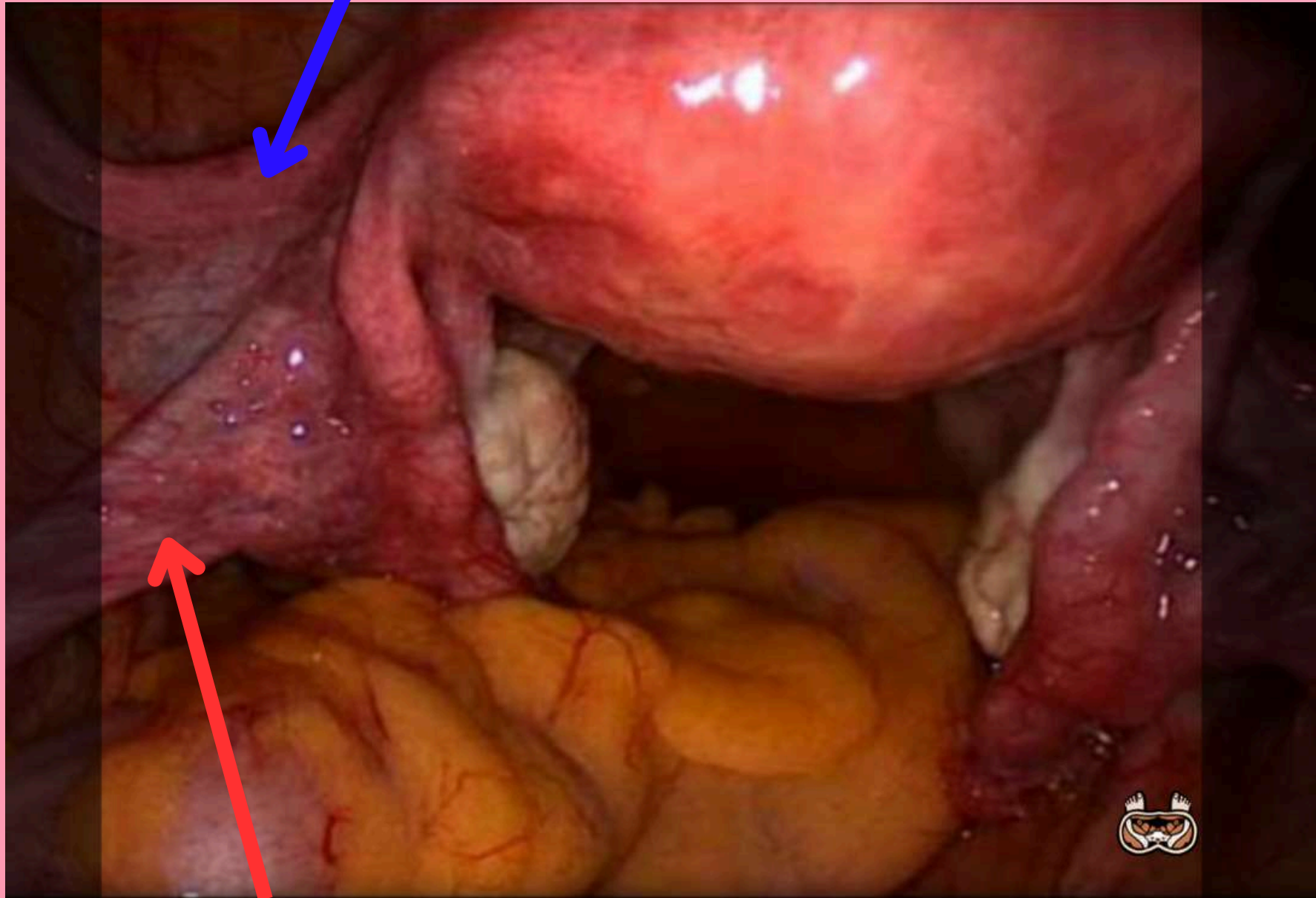

B

Q21 Identify structure **A**

- A. Ligament of ovary
- B. Suspensory ligament
- C. Uterine tube
- D. Round ligament

Q22 Identify structure **B**

- A. Ligament of ovary
- B. Suspensory ligament
- C. Uterine tube
- D. Round ligament

12



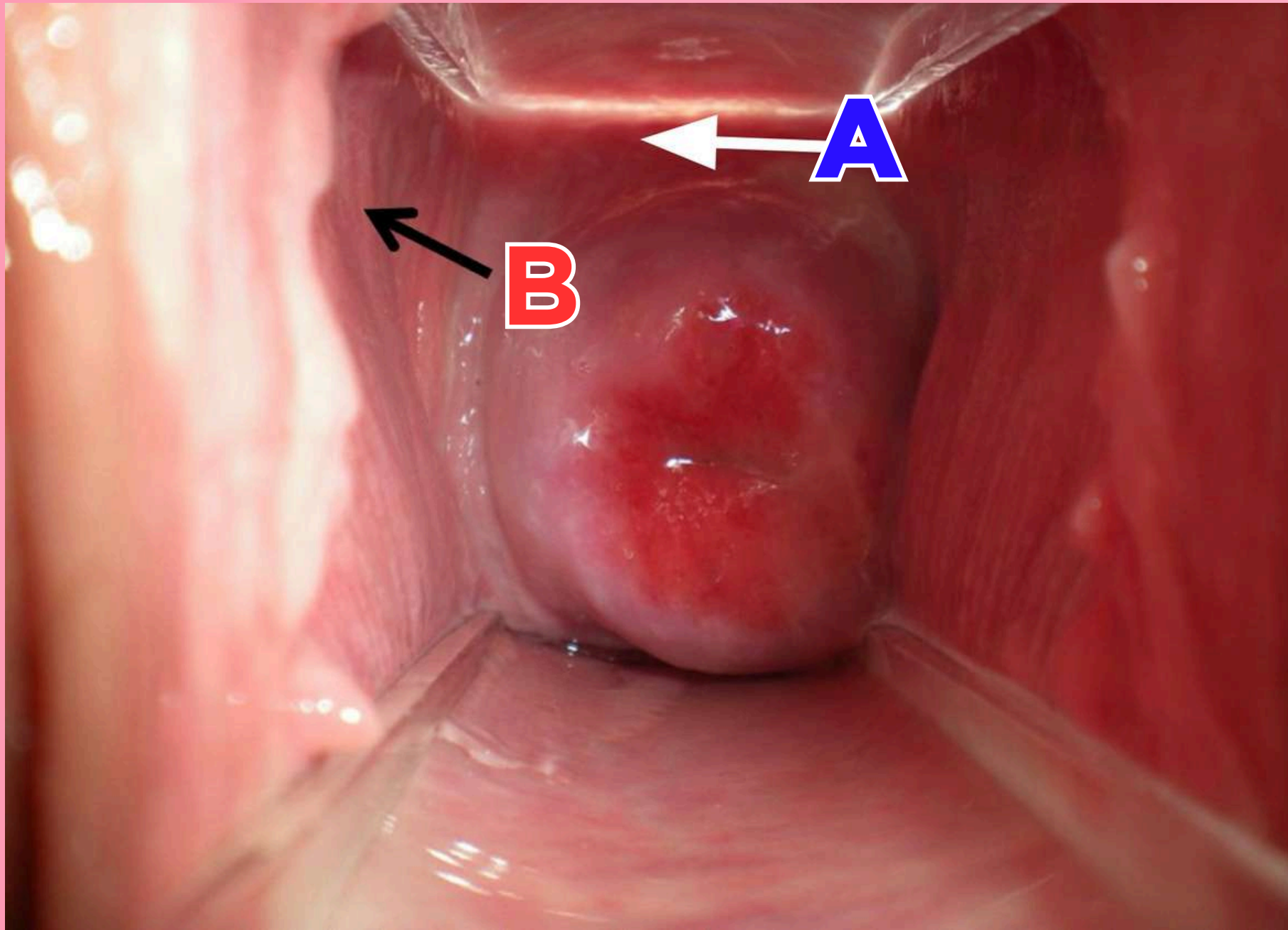

Q23 Identify structure **A**

- A. Anterior fornix
- B. Lateral fornix
- C. Posterior fornix
- D. Vaginal rugae

Q24 Identify structure **B**

- A. Anterior fornix
- B. Lateral fornix
- C. Posterior fornix
- D. Vaginal rugae

13



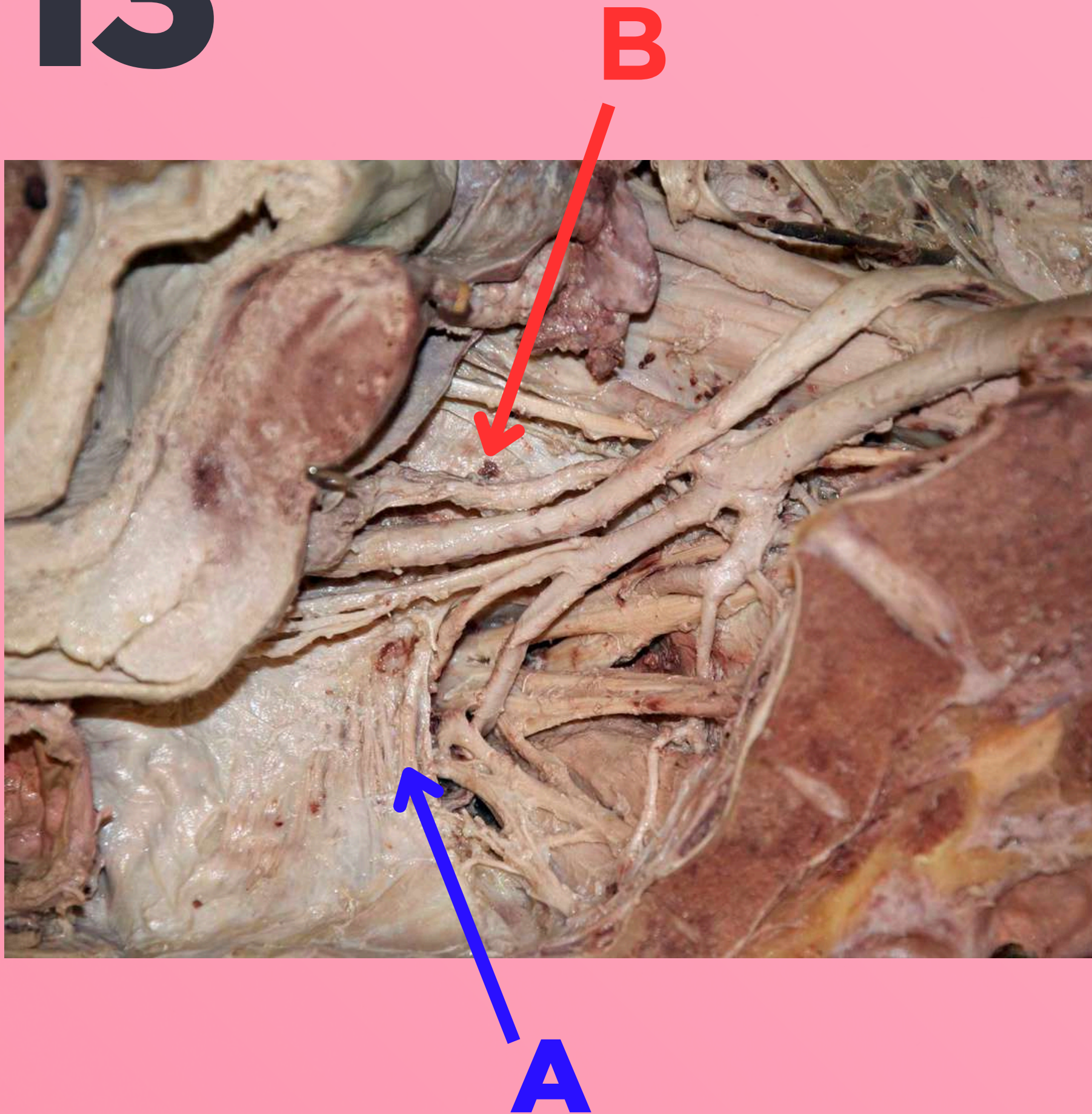

Q25 Identify muscle **A**

- A. Levator Ani m.
- B. Coccygeus m.
- C. Obturator interns m.
- D. Obturator external m.

Q26 Identify muscle **B**

- A. Levator Ani m.
- B. Coccygeus m.
- C. Obturator interns m.
- D. Obturator external m.

14



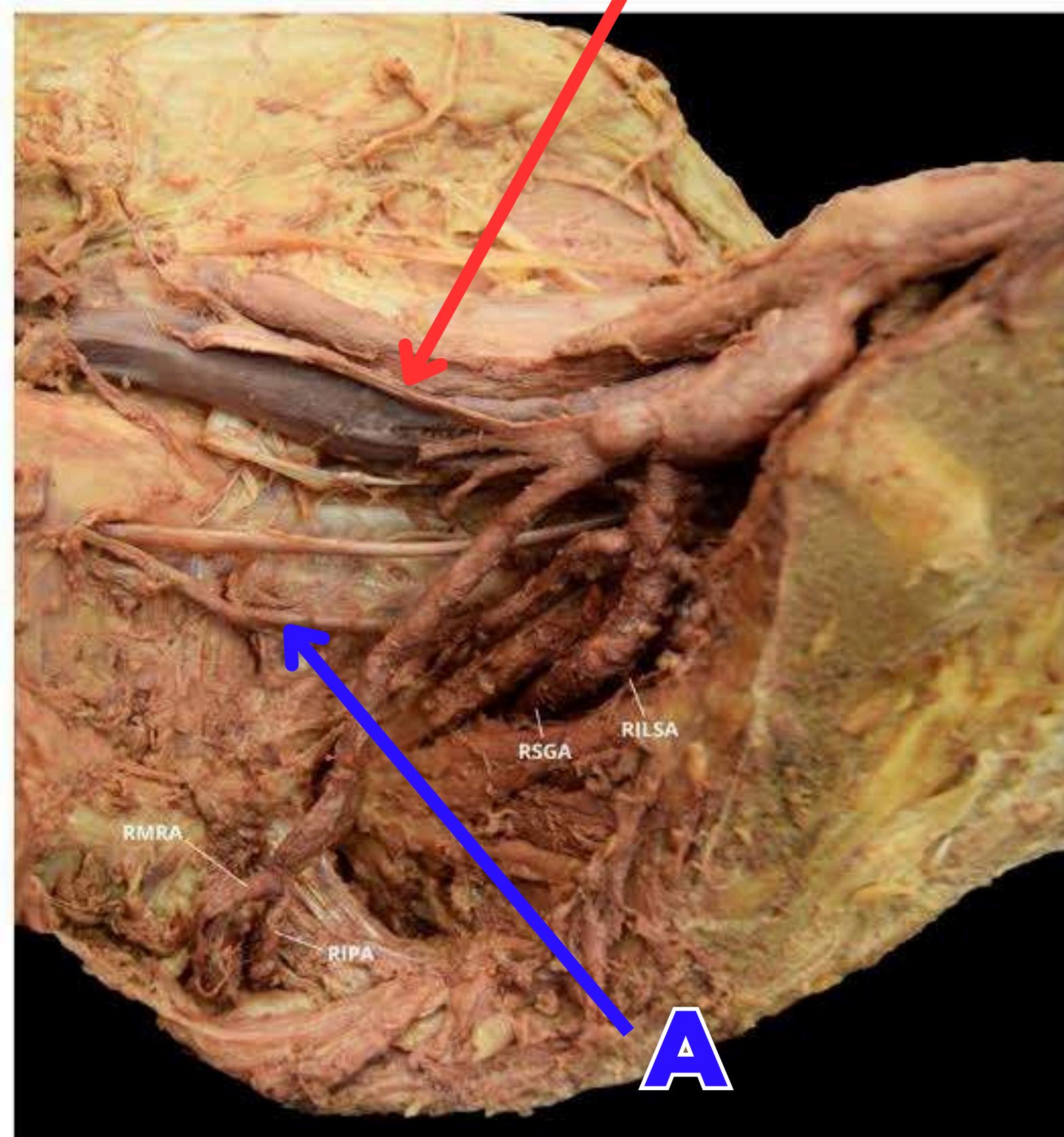

Q27 Identify vessel **A**

- A. Umbilical a.
- B. Uterine a.
- C. Obturator a.
- D. Superior gluteal a.

Q28 Identify vessel **B**

- A. Umbilical a.
- B. Uterine a.
- C. Obturator a.
- D. Superior gluteal a.

15



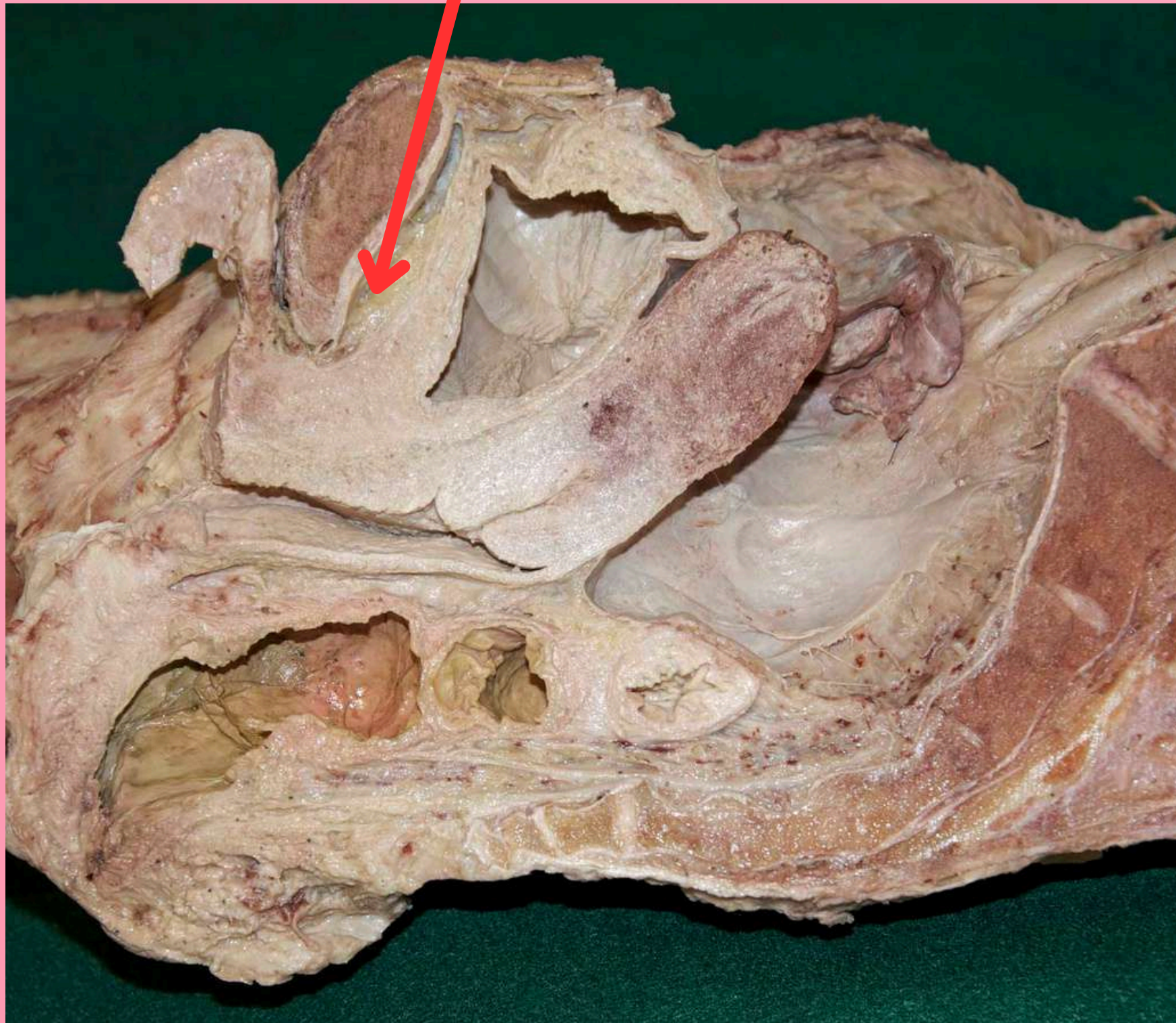

- Q29** Identify structure **A**
- A. Puboprostatic ligament
 - B. Pubovesical ligament
 - C. Rectovesical pouch
 - D. Vesicouterine pouch

- Q30** Derived from which structure?
- A. Membranous pelvic fascia
 - B. Endopelvic fascia
 - C. Hypogastric sheath
 - D. Loose areolar tissue

16



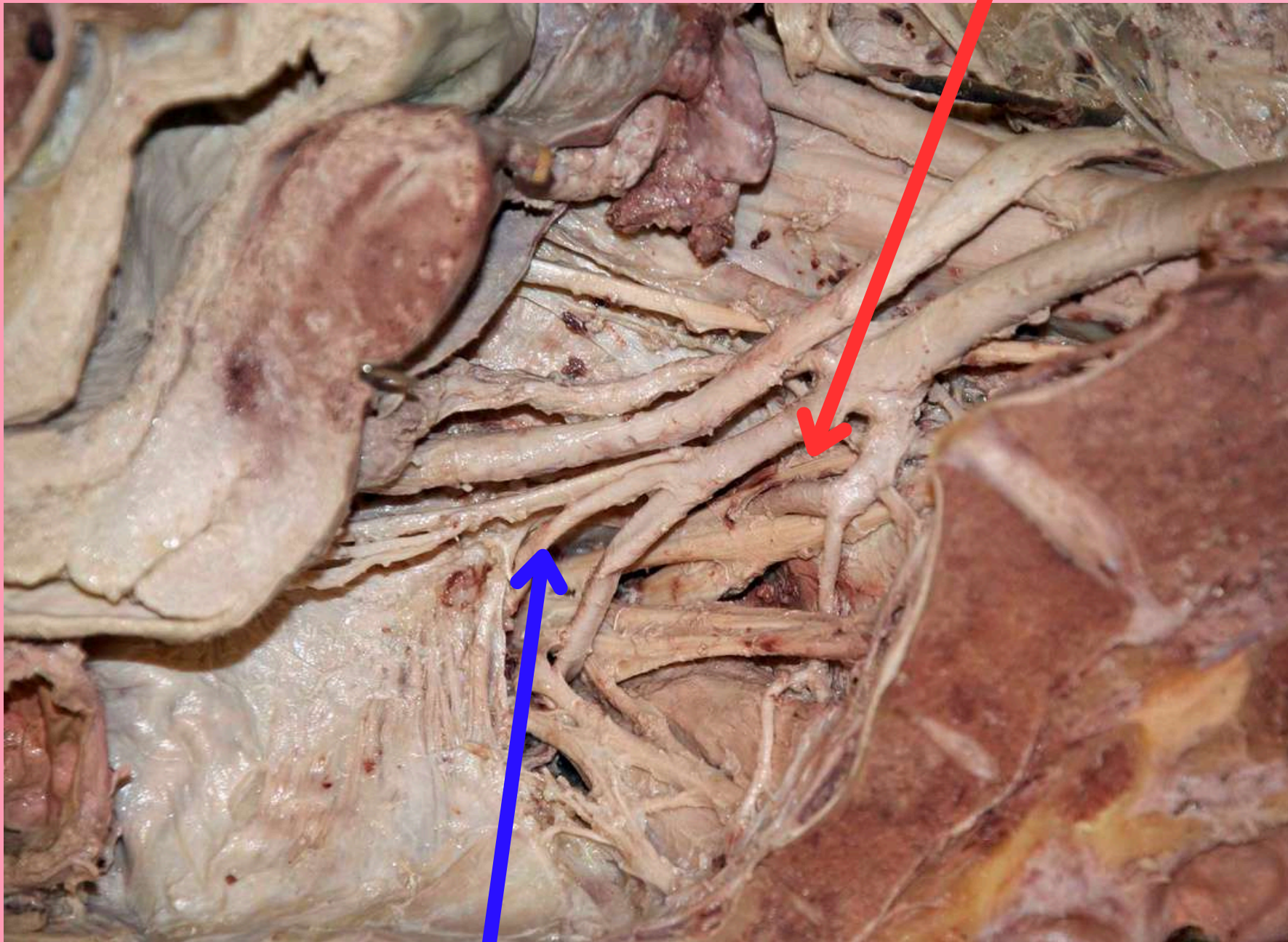

Q31 Identify structure **A**

- A. Superior gluteal a.
- B. Inferior gluteal a.
- C. Internal pudendal a.
- D. Obturator n.

Q32 Identify structure **B**

- A. Lumbosacral trunk
- B. S1
- C. S2
- D. S3

17



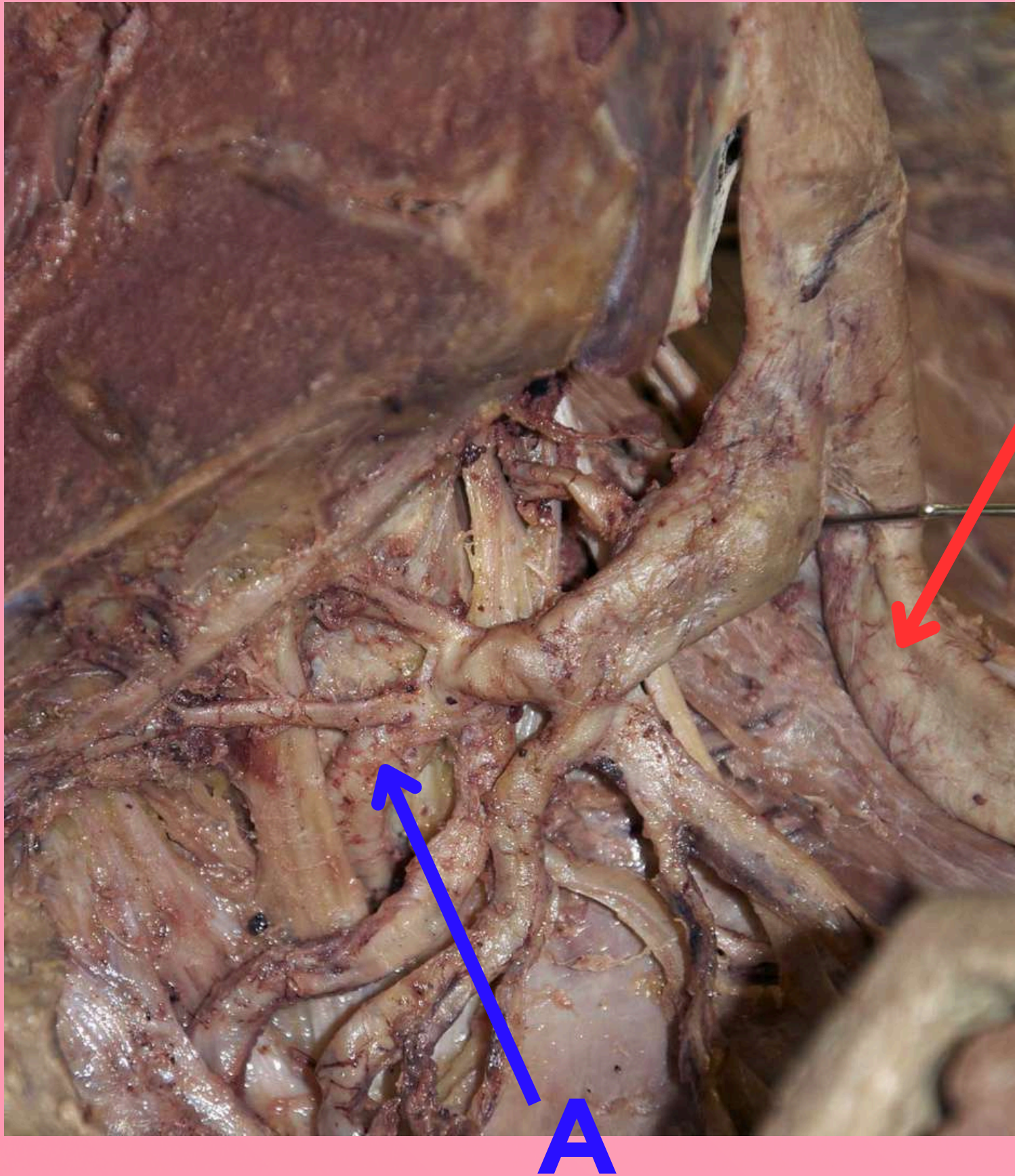

Q33 Identify structure **A**

- A. Superior gluteal a.
- B. Inferior gluteal a.
- C. Internal iliac a.
- D. External iliac a.

Q34 Identify structure **B**

- A. Superior gluteal a.
- B. Inferior gluteal a.
- C. Internal iliac a.
- D. External iliac a.

18



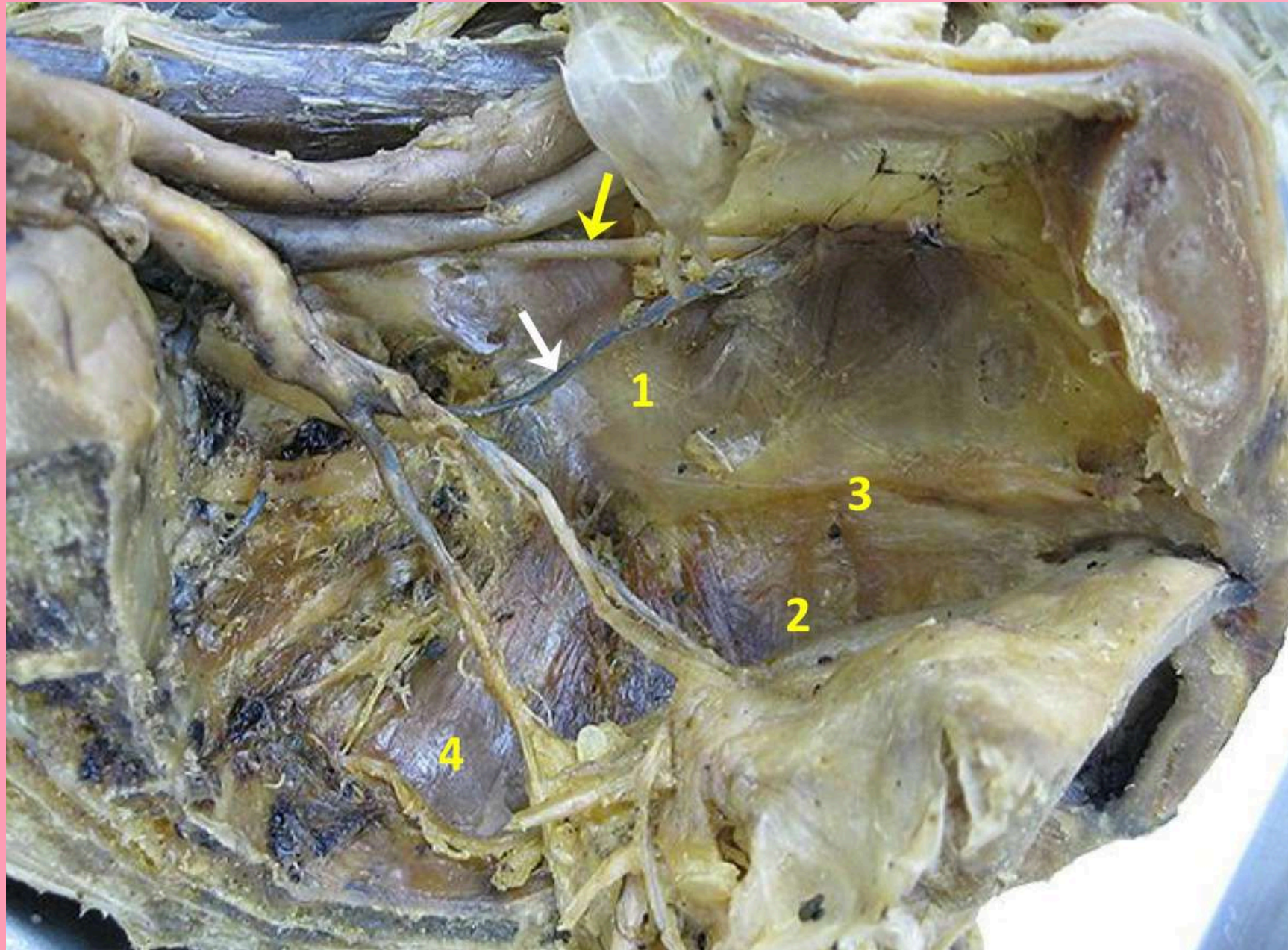

- Q35** Identify structure **2**
- A. Obturator internus m.
 - B. Obturator externus m.
 - C. Levator Ani m.
 - D. Coccygeus m.

- Q36** Identify structure **3**
- A. Tendinous arch of levator ani m.
 - B. Tendinous arch of pelvic fascia
 - C. Rectovaginal septum

19

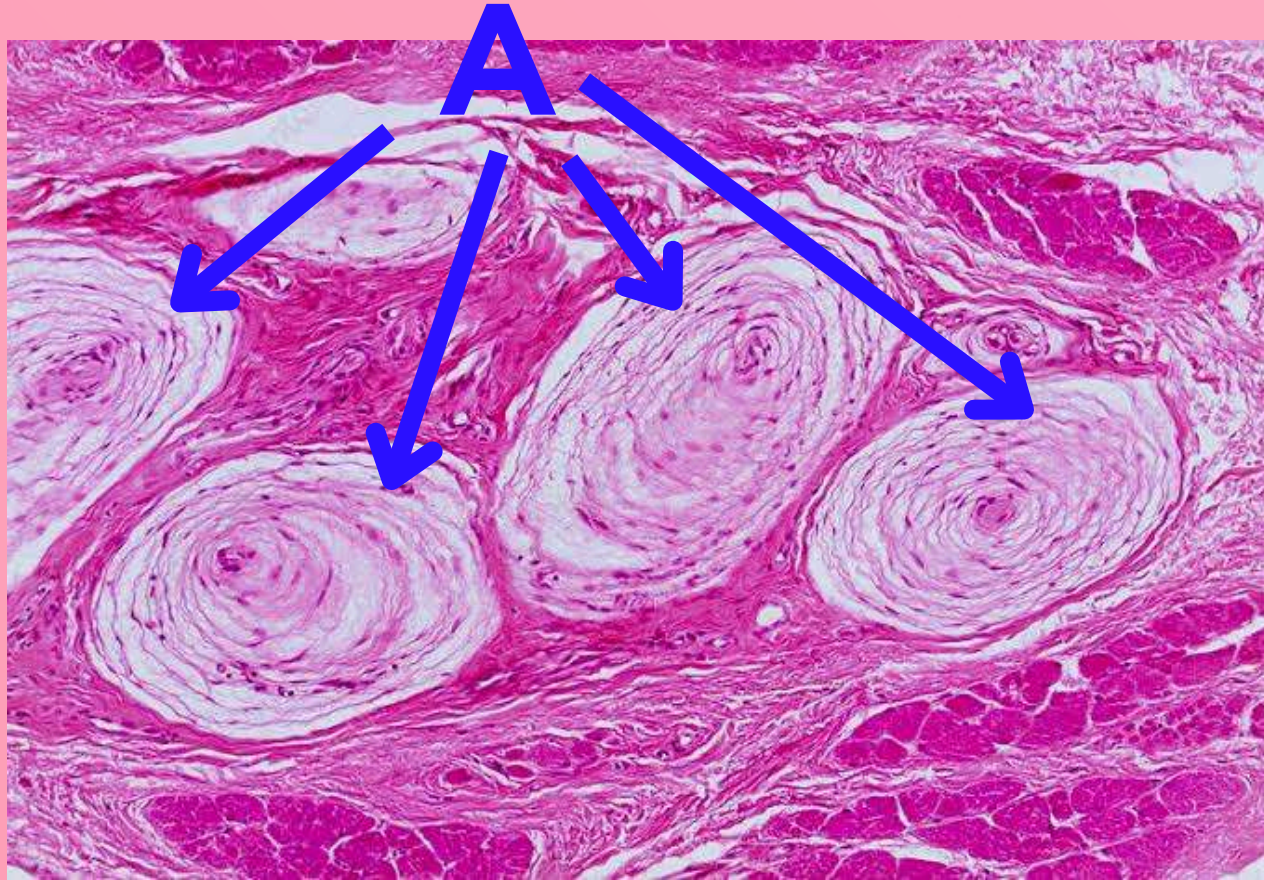

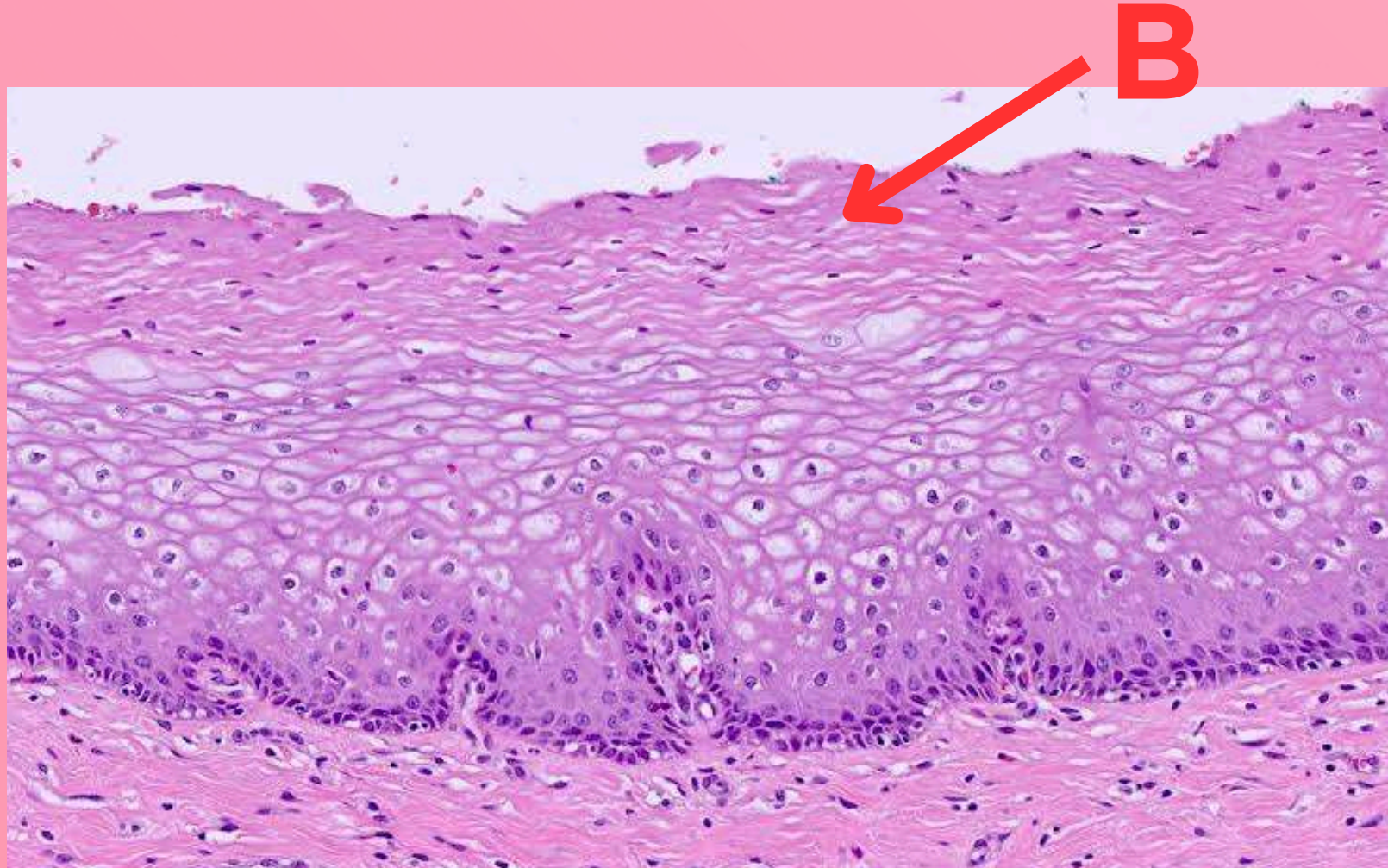

- Q37** Which structure is **A** located in?
- A. Labia minora
 - B. Labia majora and mons pubis
 - C. Clitoris
 - D. Vagina

- Q38** Which cell layer is **B**
- A. Superficial
 - B. Intermediate
 - C. Parabasal
 - D. Basal

20

Q39



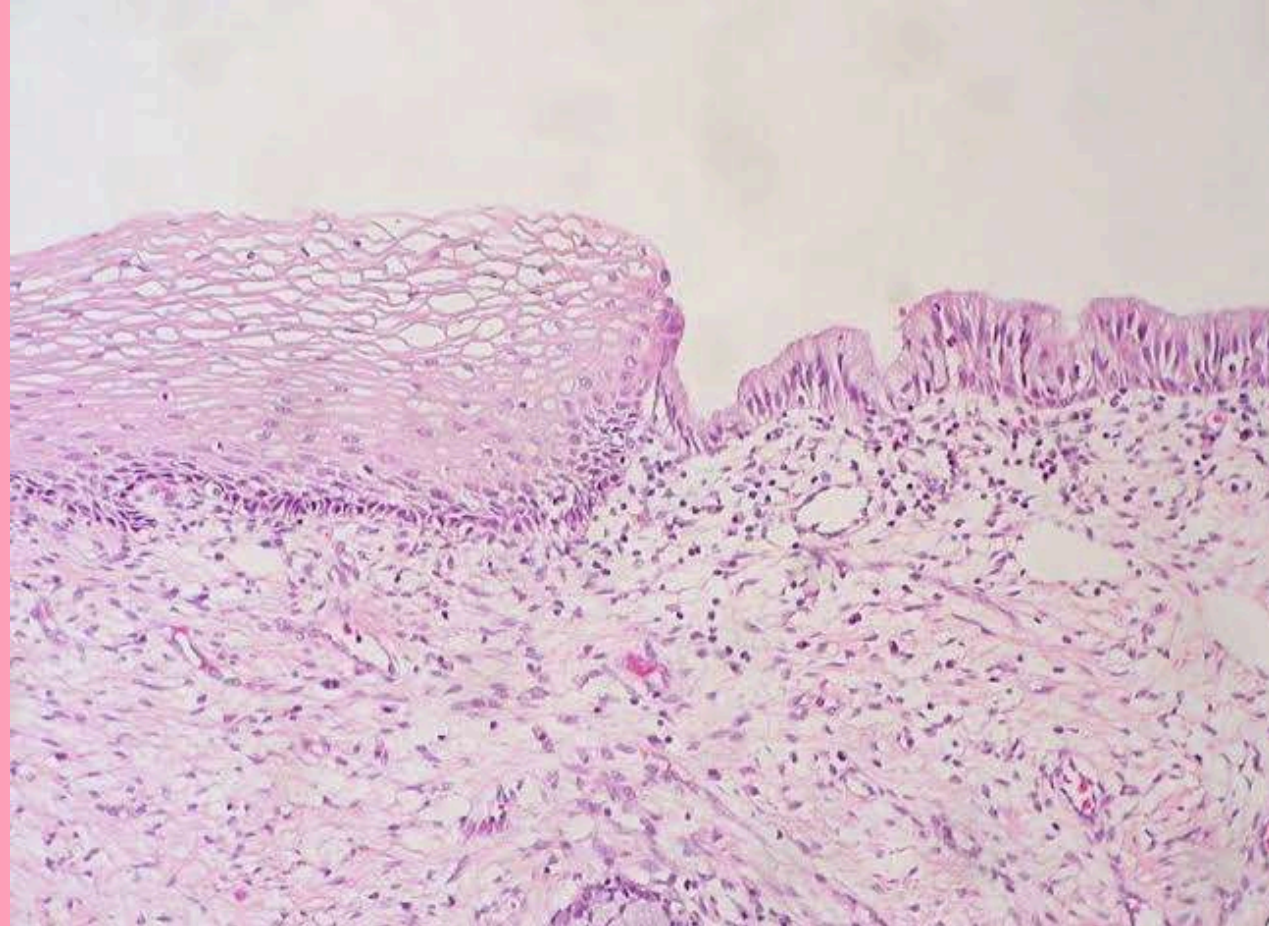

Q40

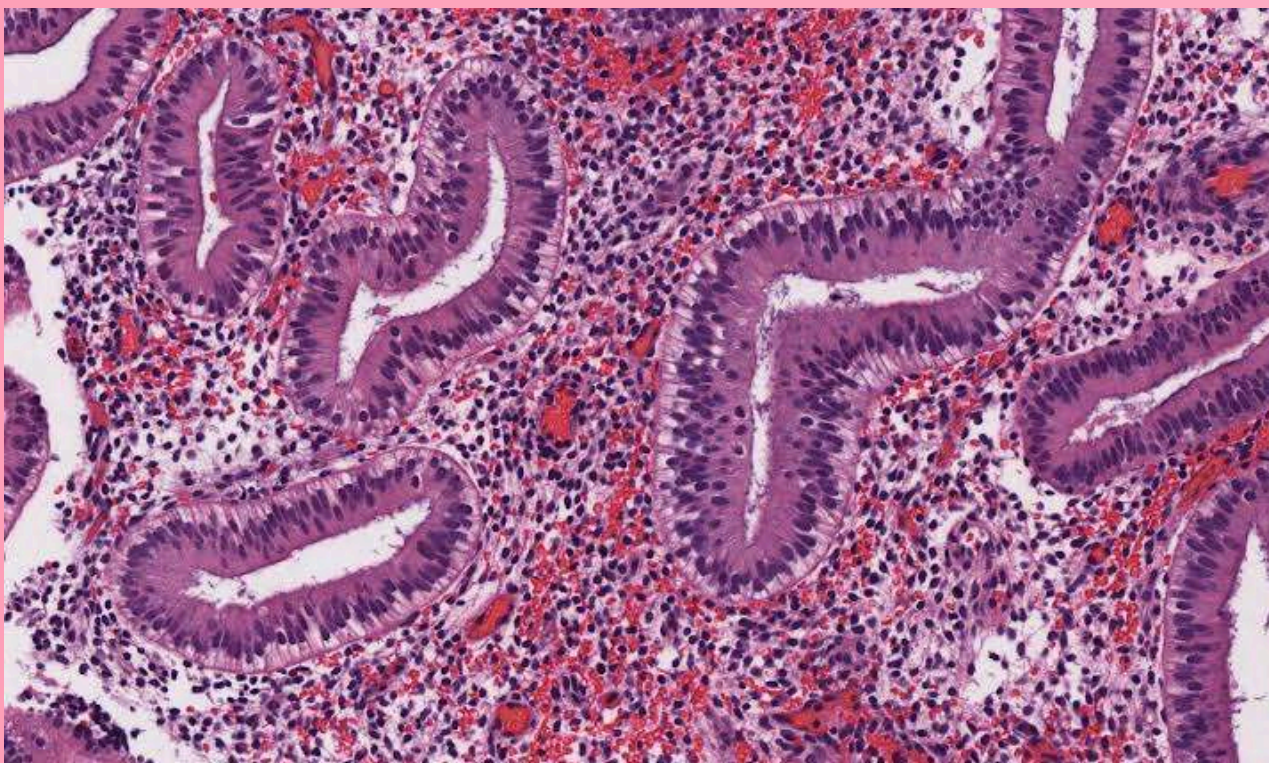

- Q39** Identify this area
- A. Transformation zone of the cervix
 - B. Marginal zone
 - C. Compact zone

- Q40** What phase of the uterus is this?
- A. Proliferative phase
 - B. Early secretory phase
 - C. Late secretory phase
 - D. Menstrual phase

21

A



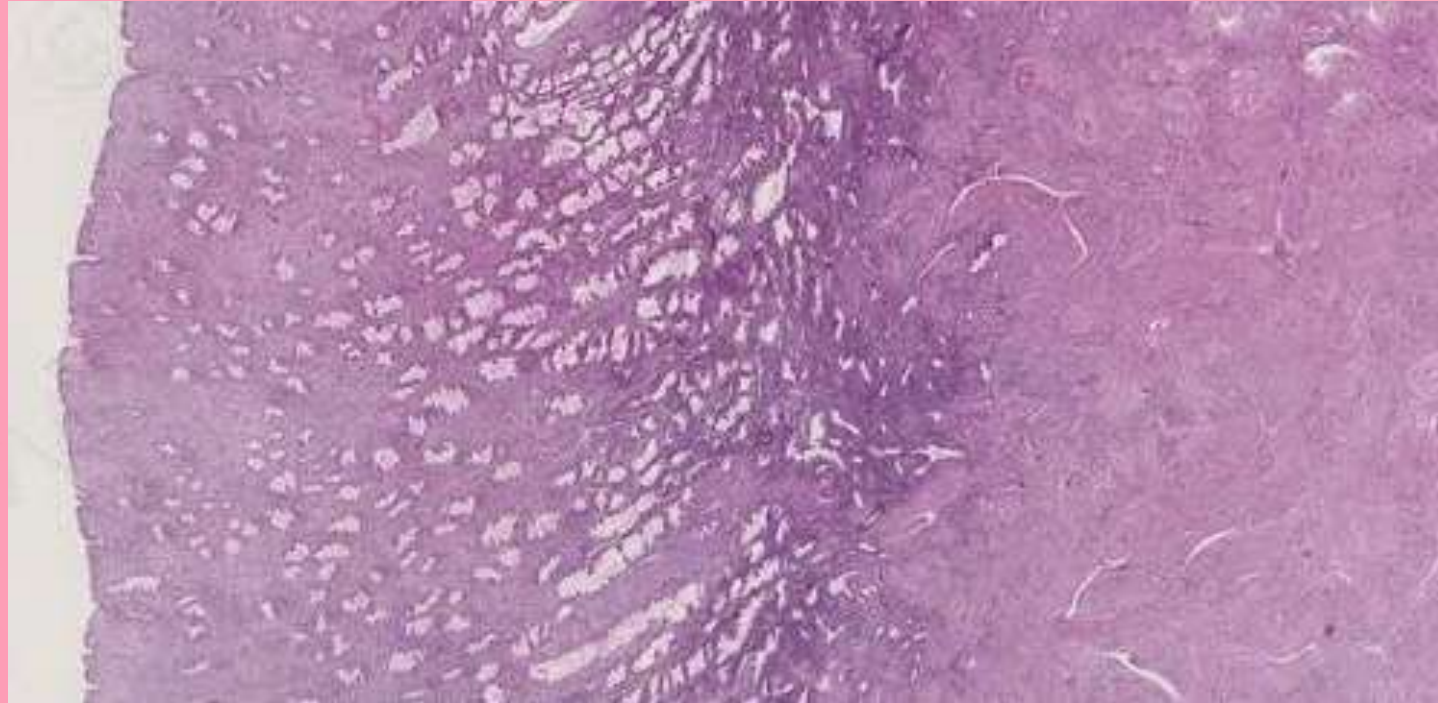

B



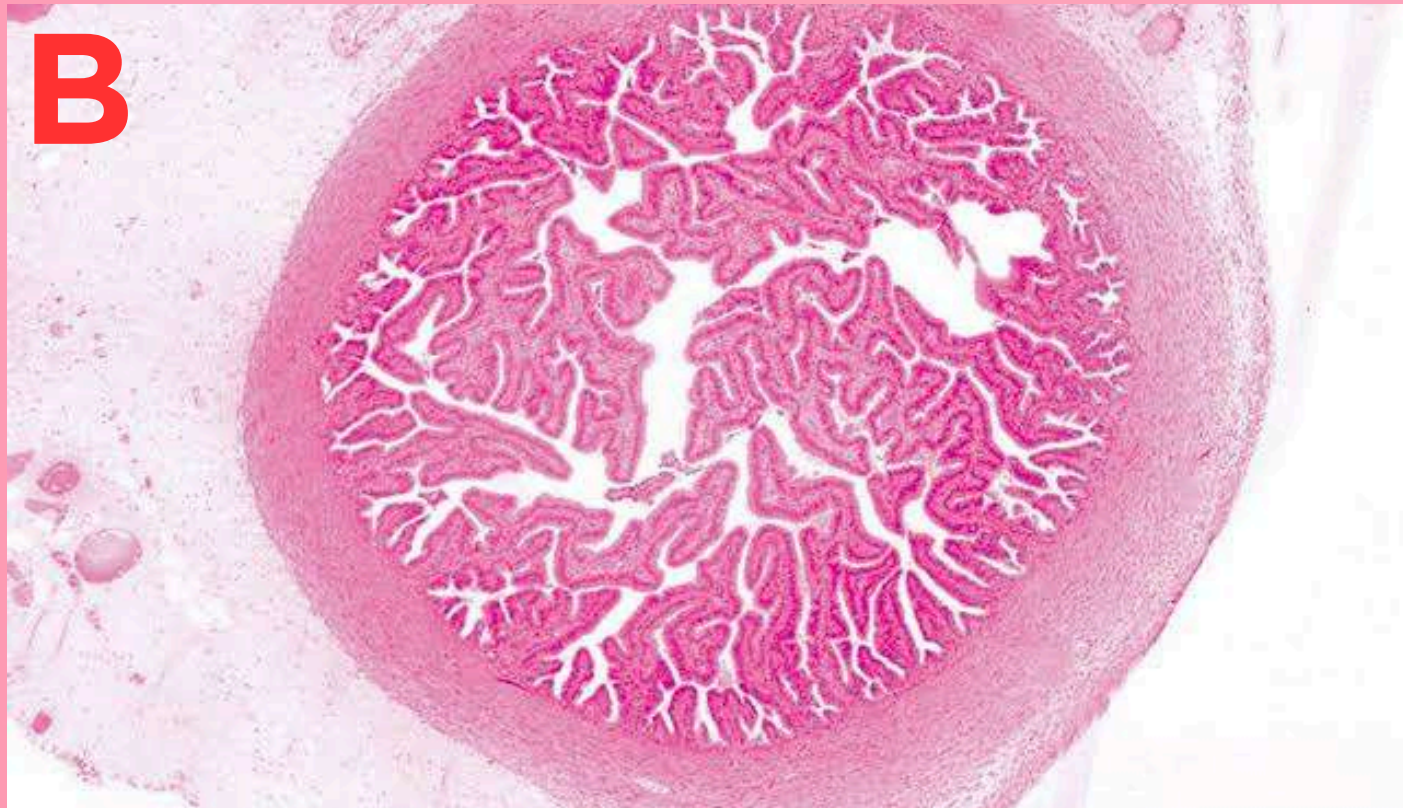

Q41 Identify structure **A**

- A. Perimetrium
- B. Myometrium
- C. Endometrium

Q42 Which part of the oviduct is **B**?

- A. Intramural
- B. Isthmus
- C. Ampulla
- D. Infundibulum

22



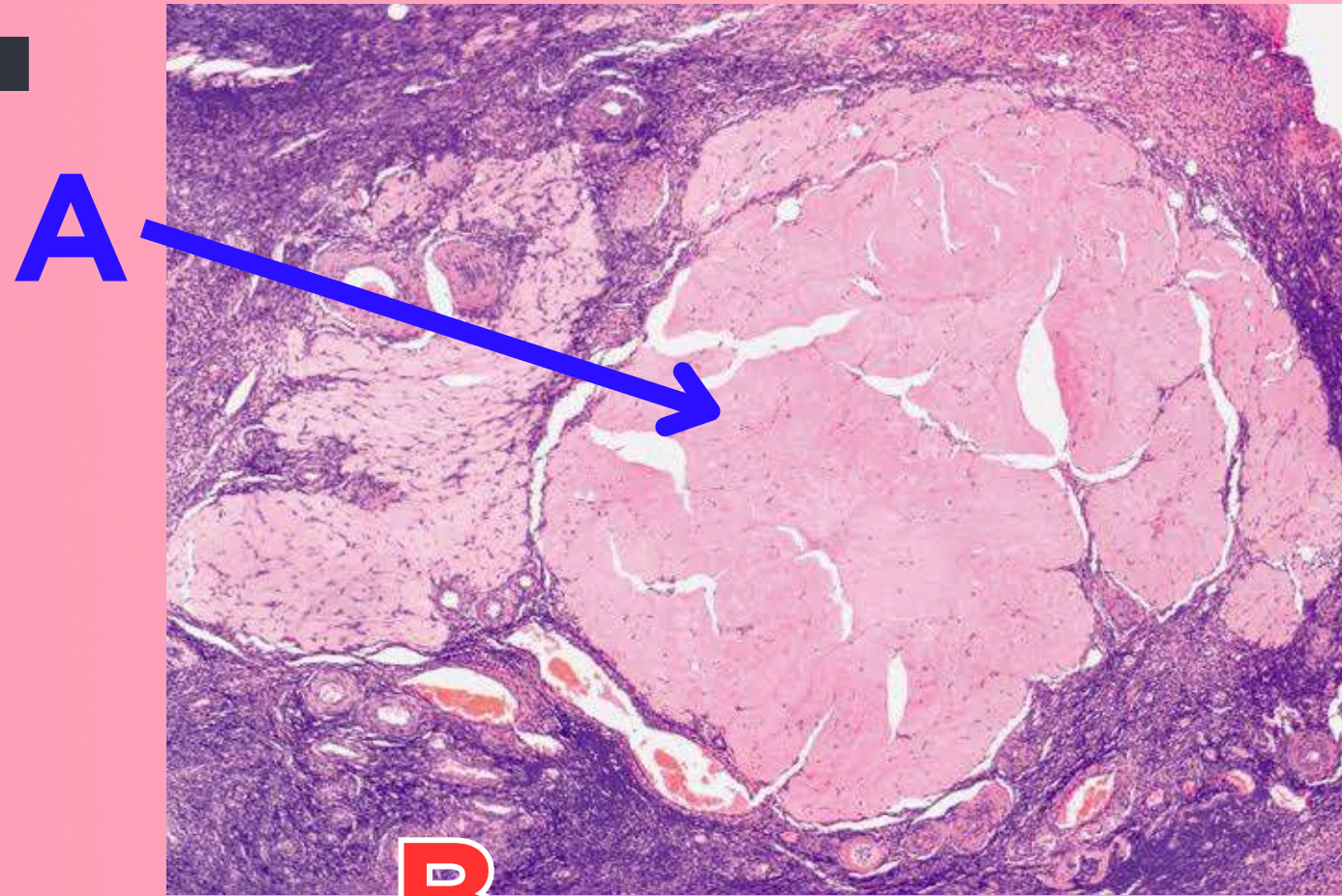

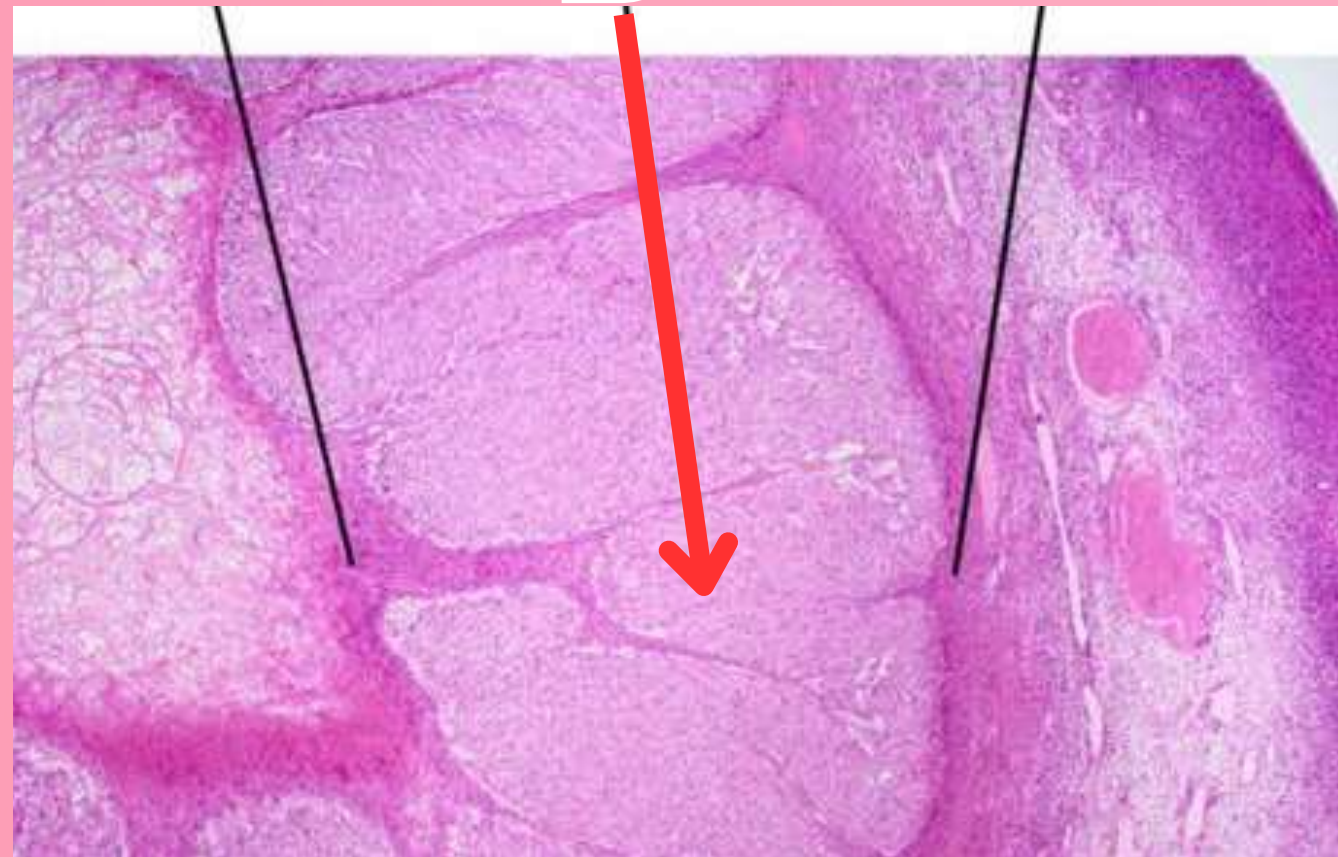

Q43 Identify structure **A**

- A. Corpus luteum
- B. Corpus albicans
- C. Graafian follicle
- D. Secondary follicle

Q44 Identify structure **B**

- A. Theca lutein cells
- B. Granulosa lutein cells
- C. Cumulus oophorus
- D. Corona radiata

23

Q45



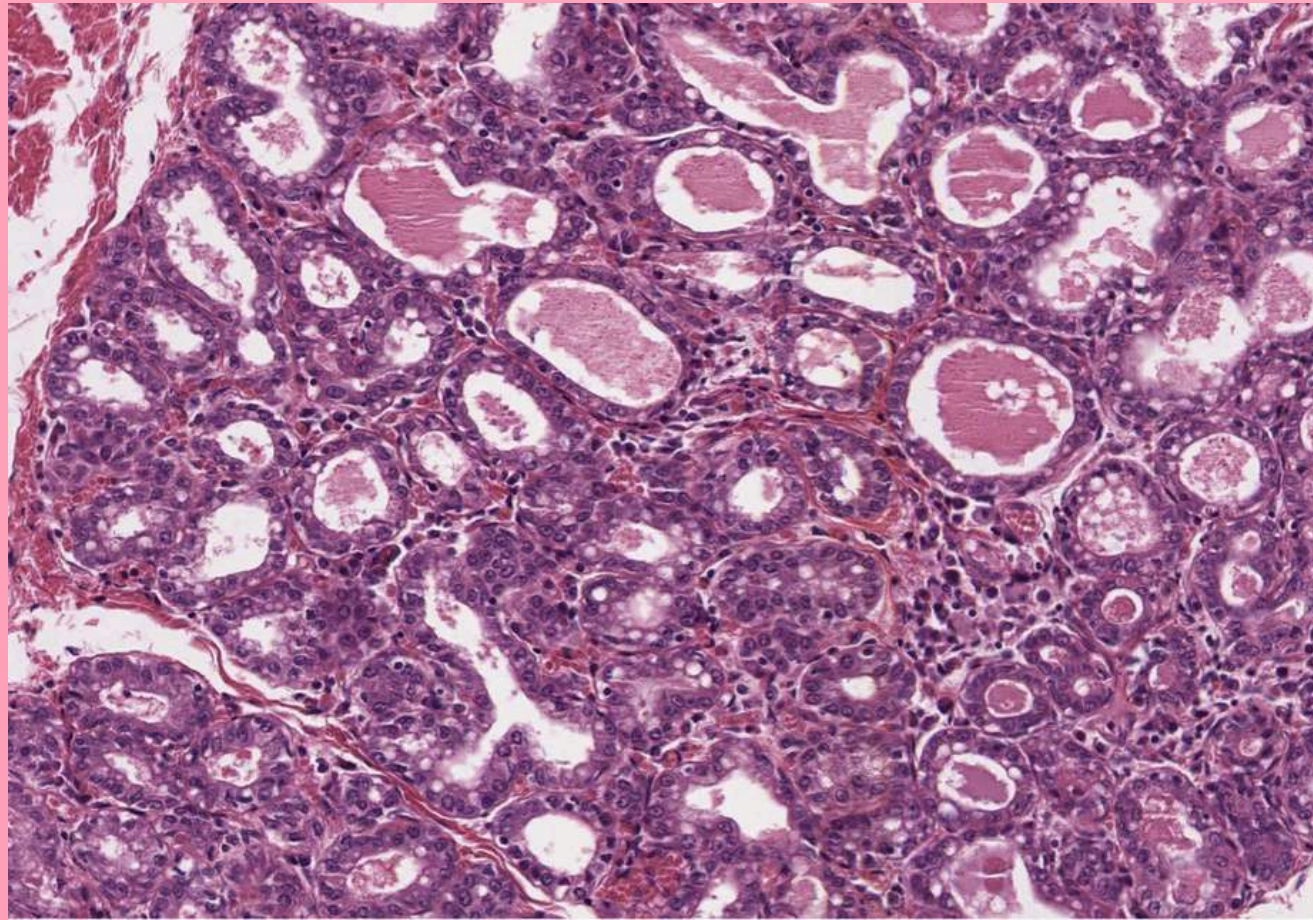

- Q45** Which phase is this mammary gland in?
- A. Active (non-lactating)
 - B. Active (lactating)
 - C. Inactive (adult)
 - D. Inactive (puberty)

Q46



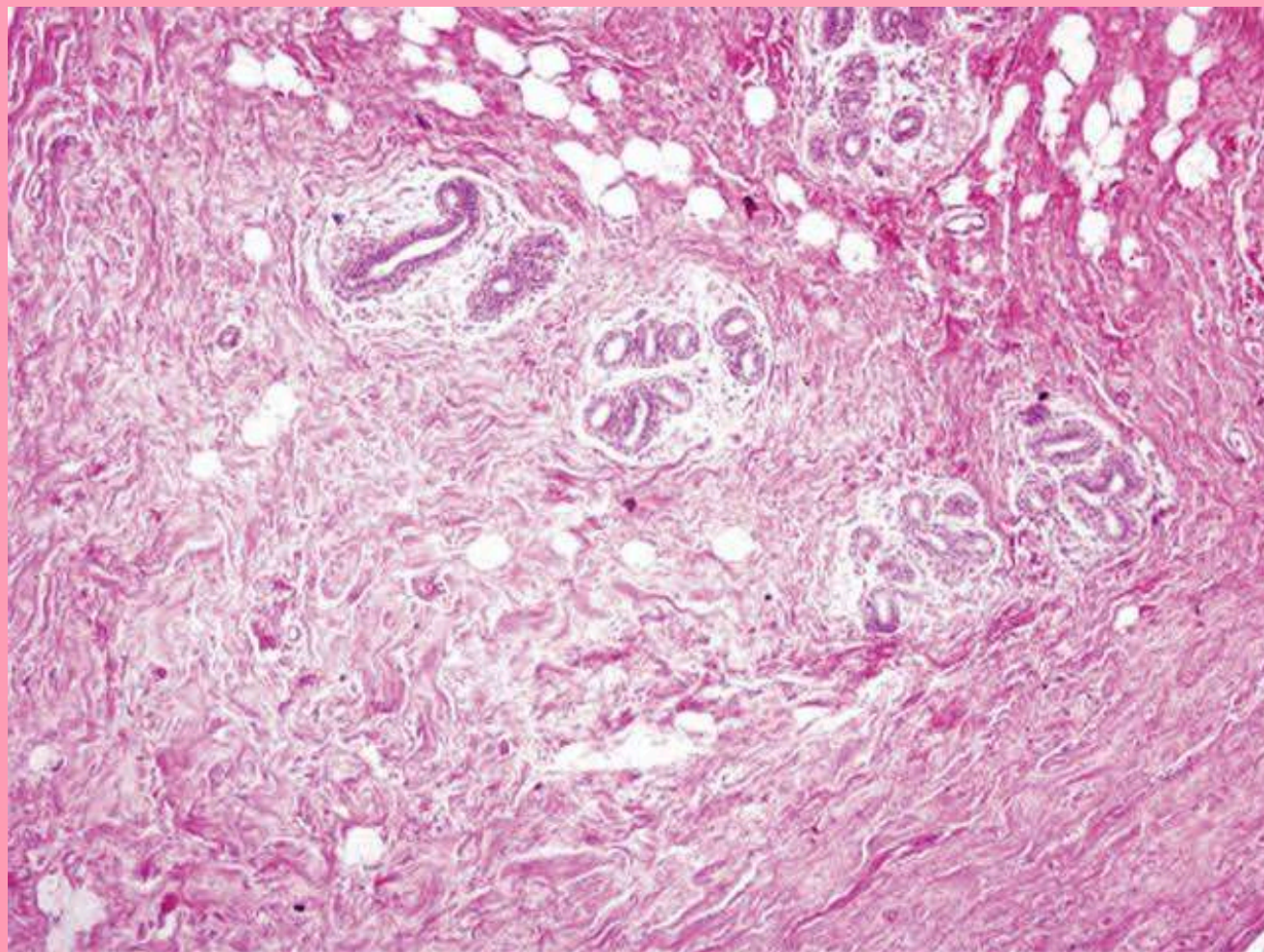

- Q46** Which phase is this mammary gland in?
- A. Active (non-lactating)
 - B. Inactive (Infant)
 - C. Inactive (adult)
 - D. Inactive (puberty)

24



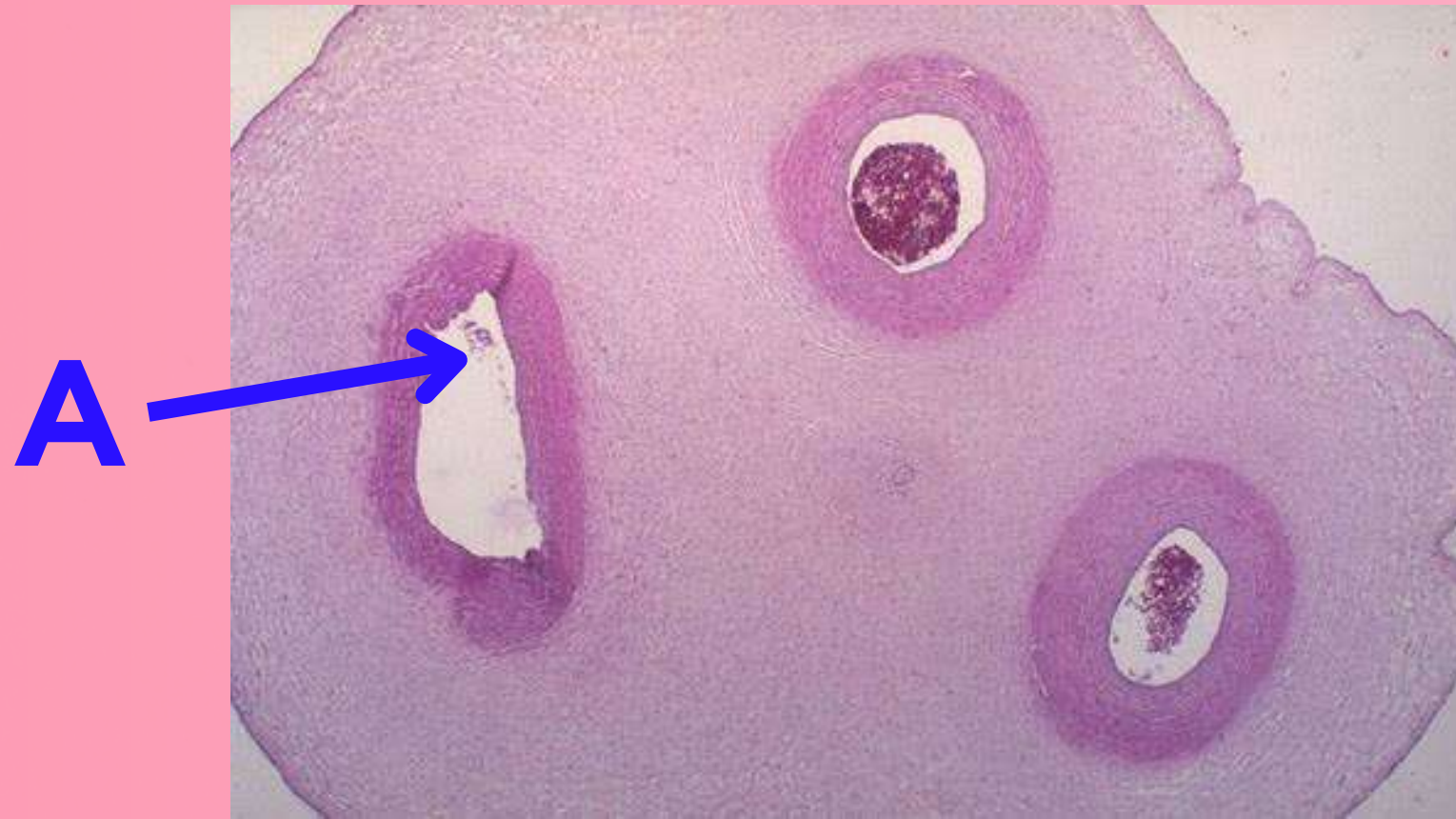

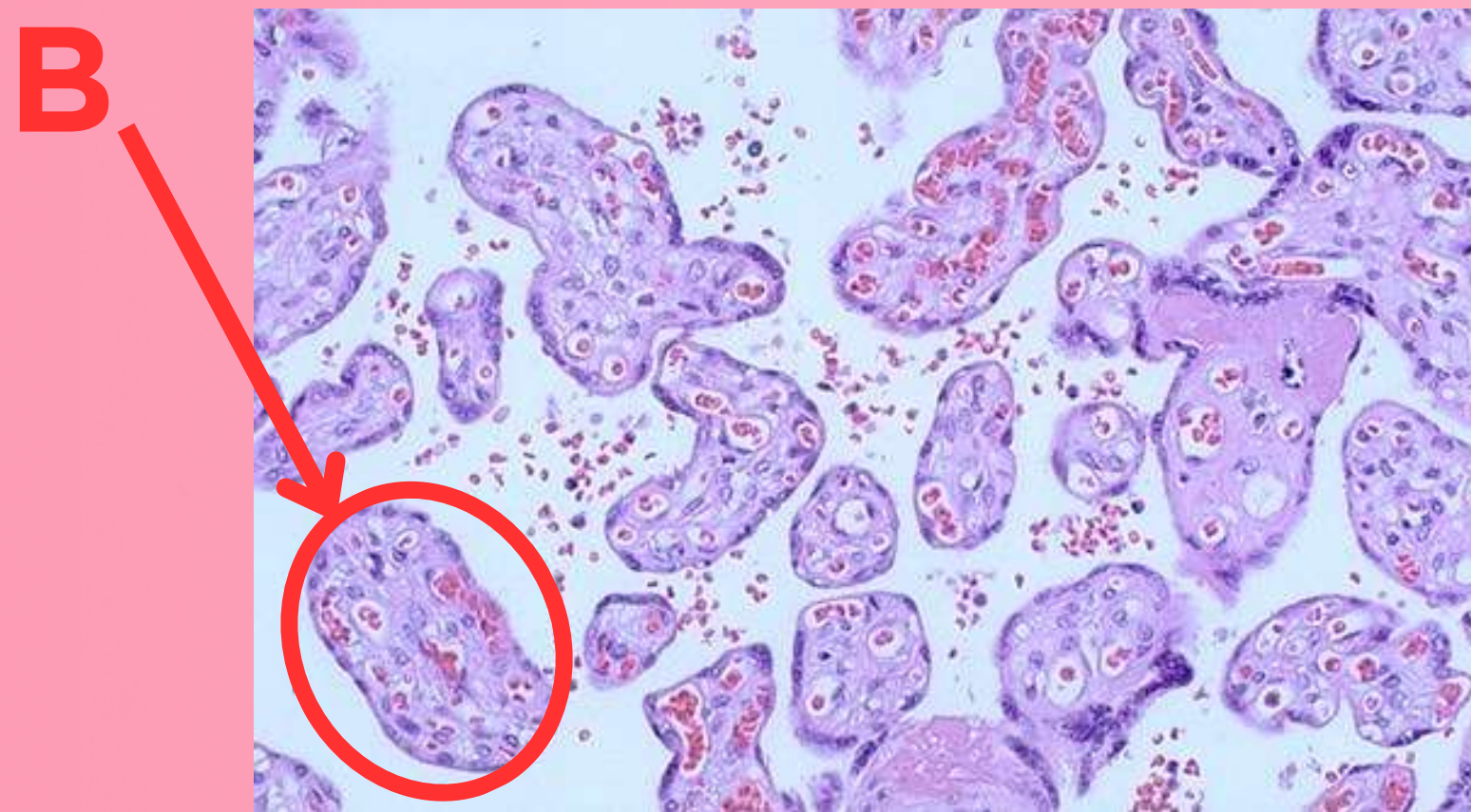

Q47 Identify structure **A**

- A. Wharton jelly
- B. Uterine a.
- C. Umbilical a.
- D. Umbilical vein

Q48 Identify structure **B**

- A. Decidua basalis
- B. Chorionic plate
- C. Chorionic villi
- D. Intervillous space

25



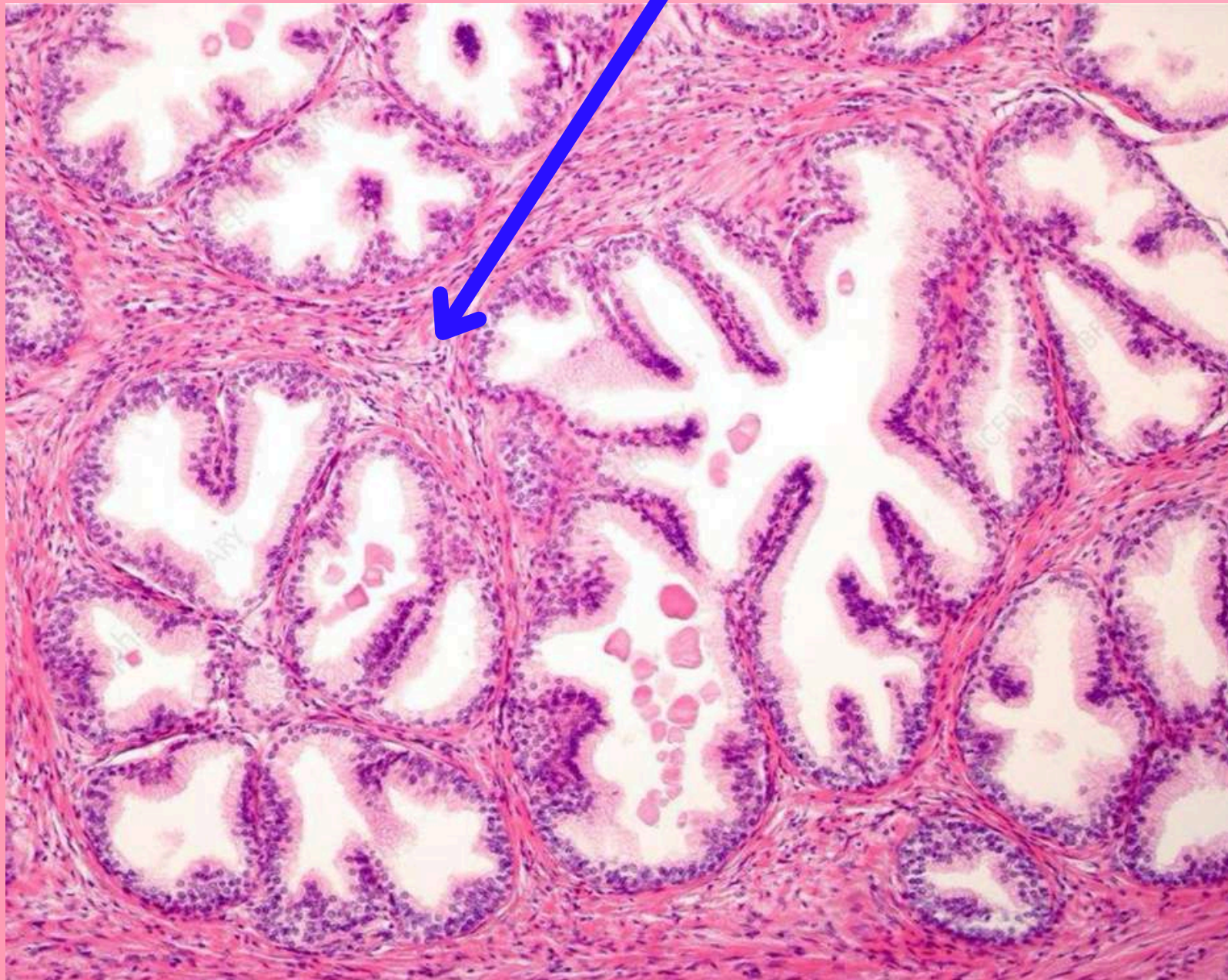

Q49 Identify this picture as a whole

- A. Seminal vesicle
- B. Prostate gland
- C. Fallopian tube
- D. Epididymis

Q50 Identify structure **A**

- A. Fibromuscular stroma
- B. Corpora amylacea
- C. Loose areolar CNT
- D. Smooth muscle

26



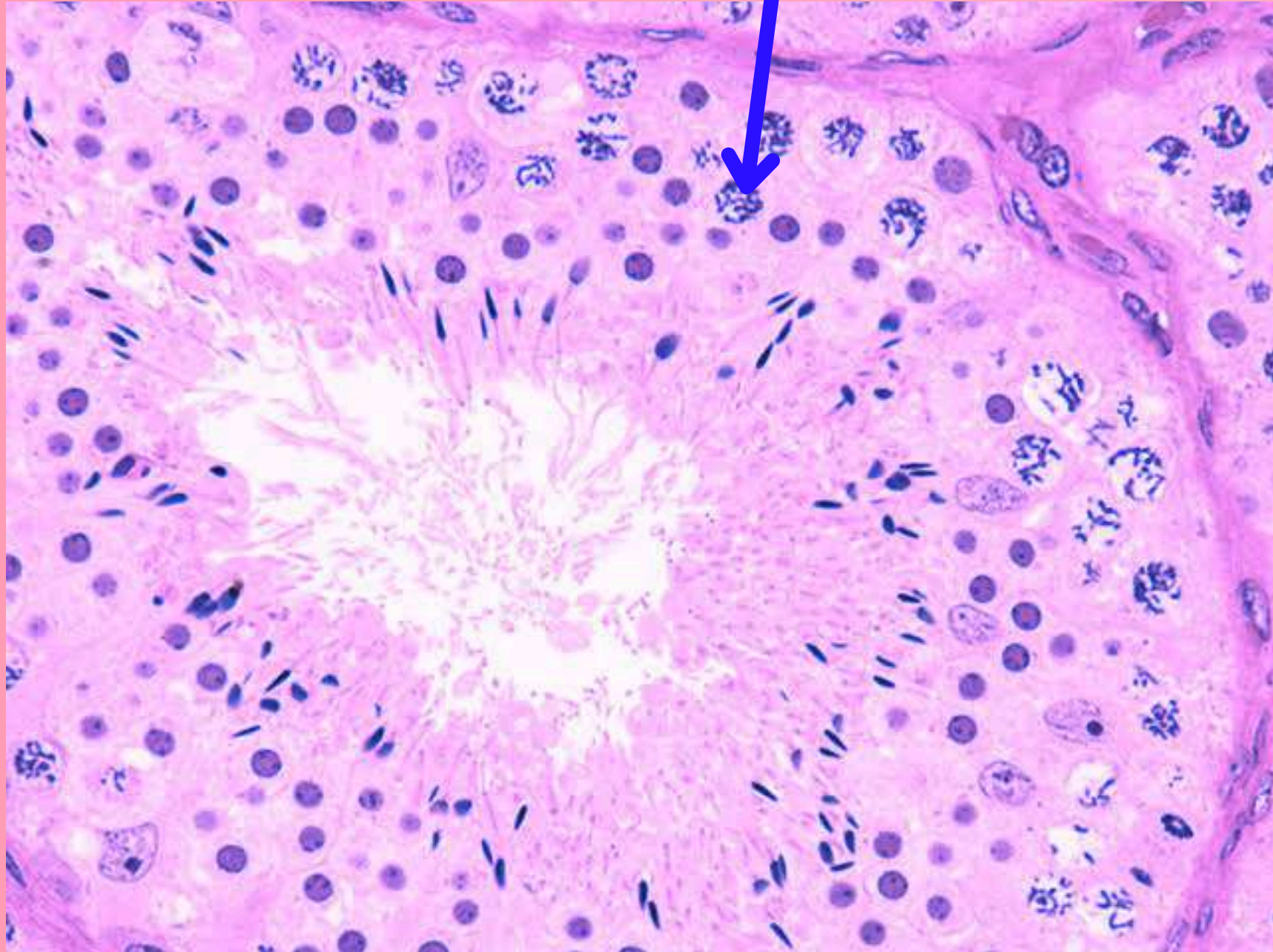

- Q51** Identify cell **A**
- A. Spermatogonia
 - B. Primary spermatocyte
 - C. Secondary spermatocyte
 - D. Early spermatid

- Q52** Which cell division phase is next?
- A. Meiosis I
 - B. Meiosis II
 - C. Mitosis
 - D. Spermiogenesis

27



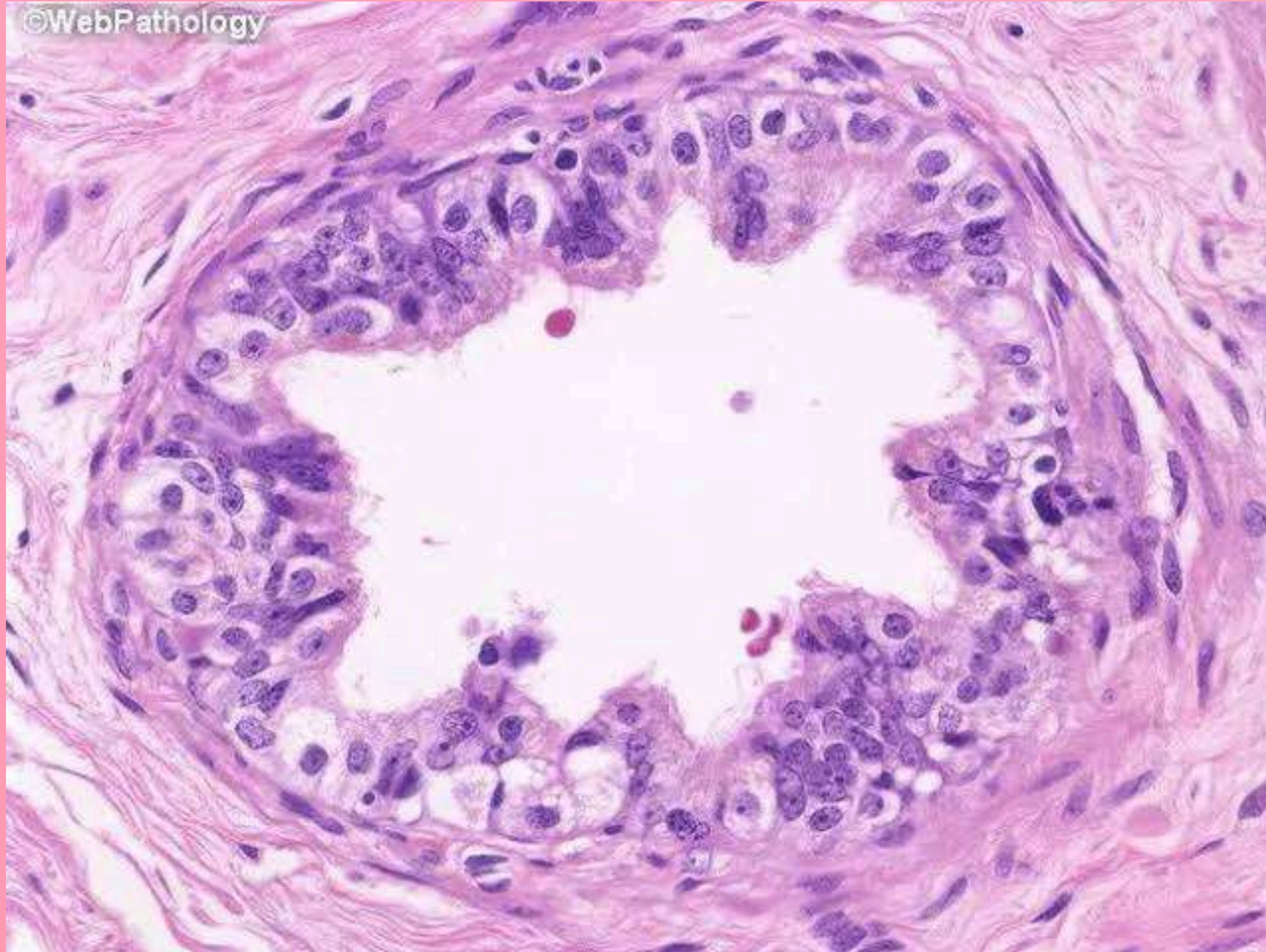

Q53 Identify this structure

- A. Straight tubule
- B. Epididymis
- C. Efferent ductules
- D. Rete testis

Q54 Tell it's apical modification

- A. Microvilli
- B. Cilia
- C. Stereocilia
- D. Microvilli and cilia

28



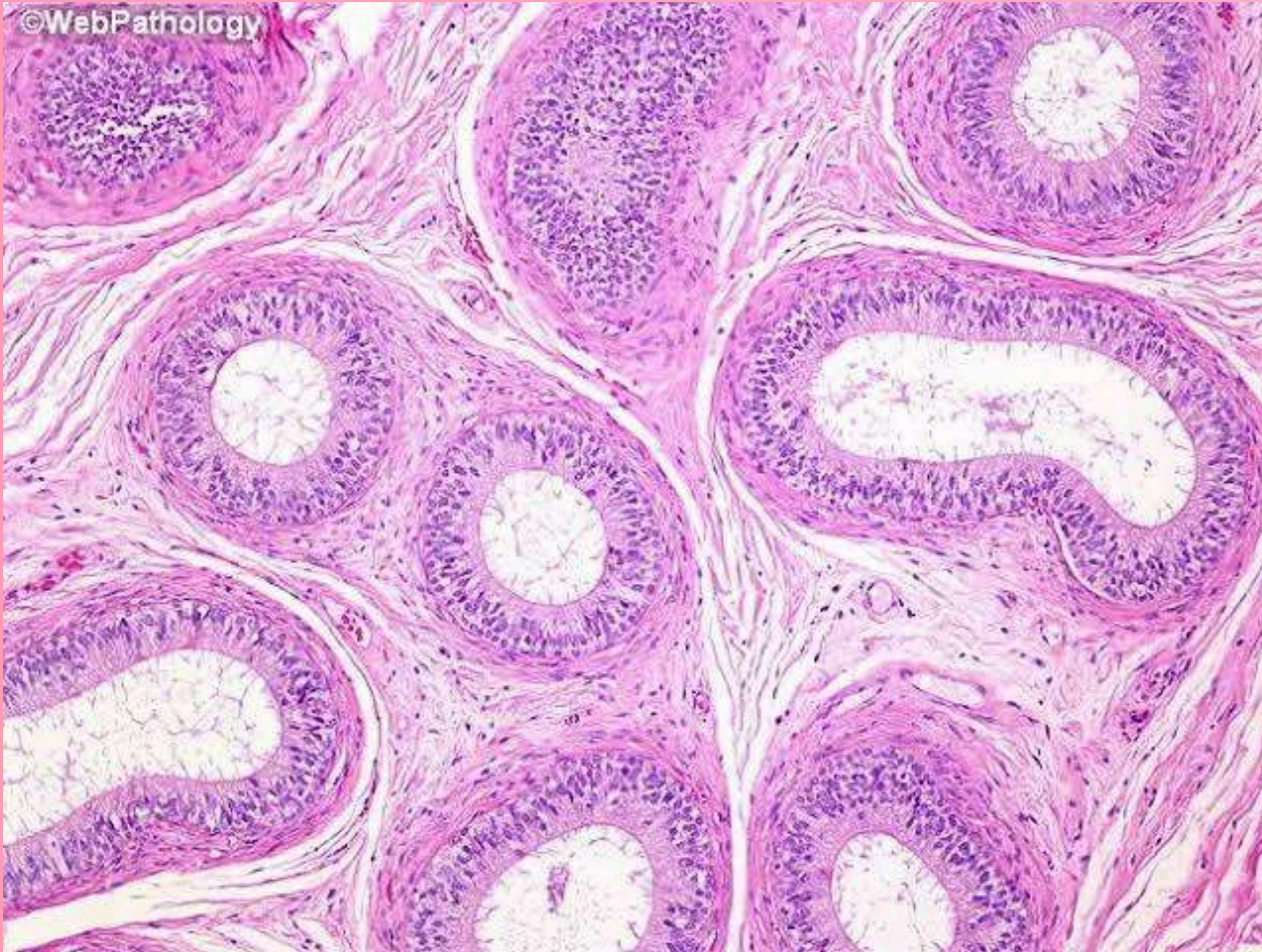

Q55 Identify this structure

- A. Straight tubule
- B. Epididymis
- C. Efferent ductules
- D. Rete testis

Q56 Tell it's apical modification

- A. Microvilli
- B. Cilia
- C. Stereocilia
- D. Microvilli and cilia

29



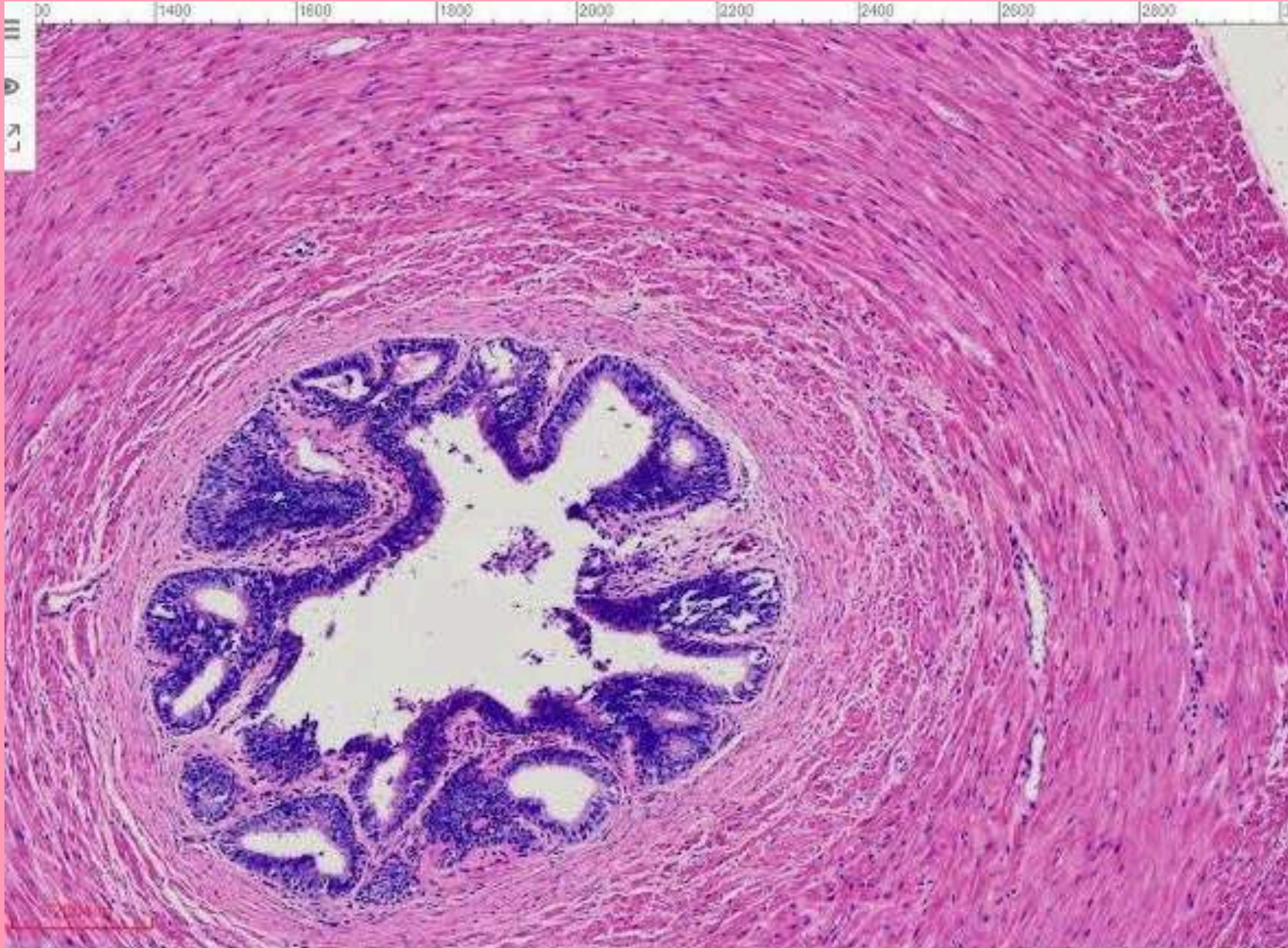

Q57 Identify this structure

- A. Prostate gland
- B. Vas deferens
- C. Seminal vesicle
- D. Cowper's gland

Q58 Which choice is correct regarding this structure?

- A. Outer circular muscle layer
- B. Middle longitudinal muscle layer
- C. Inner circular muscle layer
- D. Pseudostratified columnar epithelium
- E. Microvilli in the lumen

30



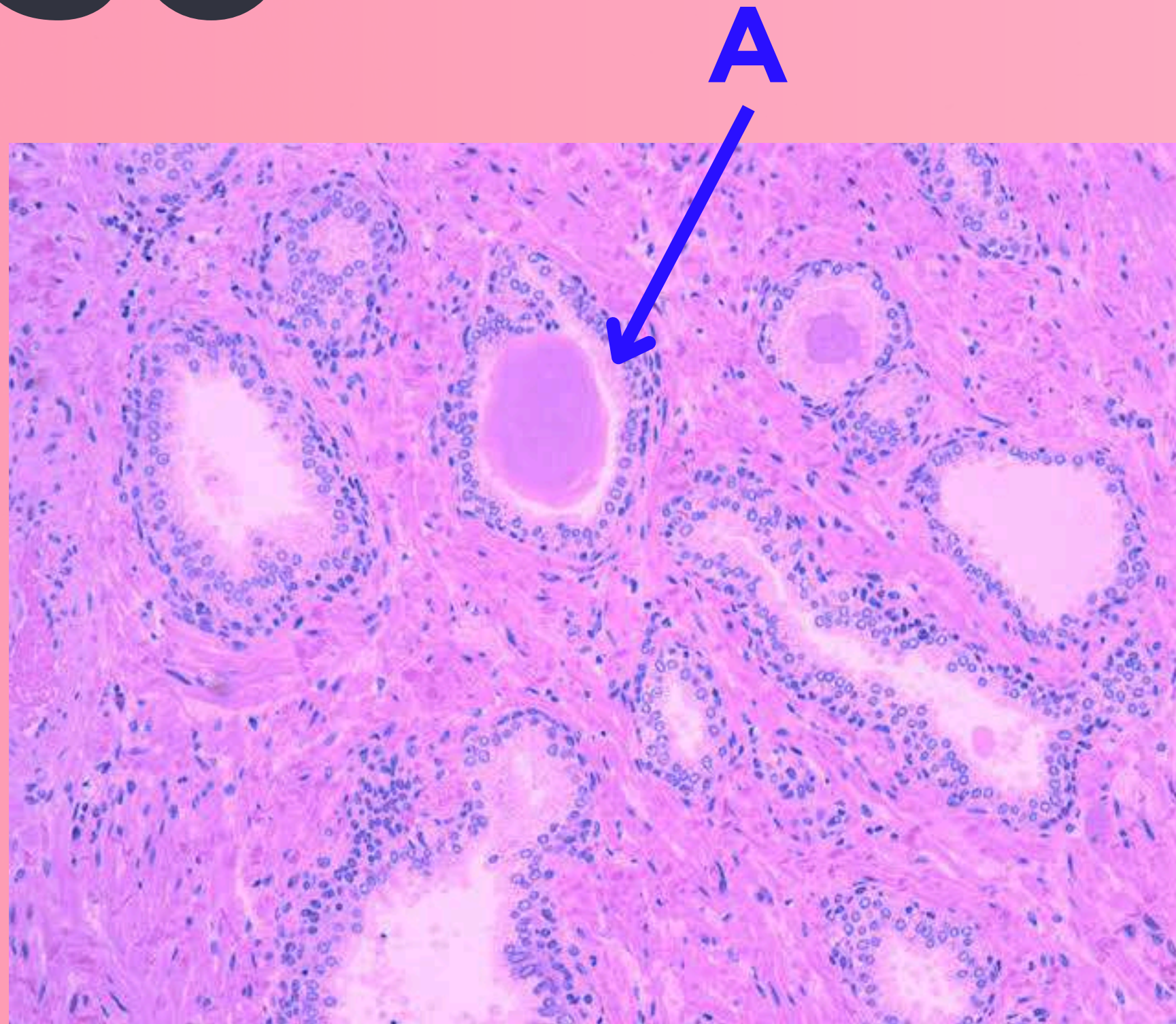

Q59 Identify this structure

- A. Prostate gland
- B. Corpus spongiosum
- C. Seminal vesicle
- D. Cowper's gland
- E. Corpus cavernosum

Q60 Secretory products of **A**?

- A. Alkaline phosphatase
- B. Acid phosphatase
- C. Prostaglandins
- D. Mucous secretion
- E. Fibrinolysin